

RESEARCH ARTICLE

First virological and pathological study of Göttingen Minipigs with Dippity Pig Syndrome (DPS)

Hina Jhelum¹, Nanna Grand², Kirsten Rosenmay Jacobsen³, Sabrina Halecker¹, Michelle Salerno⁴, Robert Prate¹, Luise Krüger⁵, Yannick Kristiansen⁵, Ludwig Krabben¹, Lars Möller⁶, Michael Laue⁶, Benedikt Kaufer¹, Kari Kaaber², Joachim Denner^{1*}

1 Institute of Virology, Free University, Berlin, Germany, **2** Scantox A/S, Lille Skensved, Denmark, **3** Ellegaard Göttingen Minipigs A/S, Dalmose, Denmark, **4** Marshall BioResources, North Rose, New York, NY, United States of America, **5** Robert Koch Institute, Berlin, Germany, **6** Robert Koch Institute, Centre for Biological Threats and Special Pathogens ZBS 4: Advanced Light and Electron Microscopy, Berlin, Germany

* Joachim.Denner@fu-berlin.de



Abstract

Dippity Pig Syndrome (DPS) is a well-known but rare complex of clinical signs affecting minipigs, which has not been thoroughly investigated yet. Clinically affected animals show acute appearance of red, exudating lesions across the spine. The lesions are painful, evidenced by arching of the back (dipping), and the onset of clinical signs is generally sudden. In order to understand the pathogenesis, histological and virological investigations were performed in affected and unaffected Göttingen Minipigs (GöMPs). The following DNA viruses were screened for using PCR-based methods: Porcine cytomegalovirus (PCMV), which is a porcine roseolovirus (PCMV/PRV), porcine lymphotropic herpesviruses (PLHV-1, PLHV-2, PLHV-3), porcine circoviruses (PCV1, PCV2, PCV3, PCV4), porcine parvovirus 1 (PPV1), and Torque Teno sus viruses (TTSuV1, TTSuV2). Screening was also performed for integrated porcine endogenous retroviruses (PERV-A, PERV-B, PERV-C) and recombinant PERV-A/C and their expression as well as for the RNA viruses hepatitis E virus (HEV) and SARS-CoV-2. Eight clinically affected and one unaffected GöMPs were analyzed. Additional unaffected minipigs had been analyzed in the past. The analyzed GöMPs contained PERV-A and PERV-B integrated in the genome, which are present in all pigs and PERV-C, which is present in most, but not all pigs. In one affected GöMPs recombinant PERV-A/C was detected in blood. In this animal a very high expression of PERV mRNA was observed. PCMV/PRV was found in three affected animals, PCV1 was found in three animals with DPS and in the unaffected minipig, and PCV3 was detected in two animals with DPS and in the unaffected minipig. Most importantly, in one animal only PLHV-3 was detected. It was found in the affected and unaffected skin, and in other organs. Unfortunately, PLHV-3 could not be studied in all other affected minipigs. None of the other viruses were detected and using electron microscopy, no virus particles were found in the affected skin. No porcine virus RNA with exception of PERV and astrovirus RNA were detected in the affected skin by next generation sequencing. This data identified some virus infections in GöMPs with DPS and assign a special role to PLHV-3. Since PCMV/PRV, PCV1, PCV3 and PLHV-3 were

OPEN ACCESS

Citation: Jhelum H, Grand N, Jacobsen KR, Halecker S, Salerno M, Prate R, et al. (2023) First virological and pathological study of Göttingen Minipigs with Dippity Pig Syndrome (DPS). PLoS ONE 18(6): e0281521. <https://doi.org/10.1371/journal.pone.0281521>

Editor: Daniel Oladimeji Oluwayelu, University of Ibadan Faculty of Veterinary Medicine, NIGERIA

Received: February 6, 2023

Accepted: May 24, 2023

Published: June 15, 2023

Copyright: © 2023 Jhelum et al. This is an open access article distributed under the terms of the [Creative Commons Attribution License](https://creativecommons.org/licenses/by/4.0/), which permits unrestricted use, distribution, and reproduction in any medium, provided the original author and source are credited.

Data Availability Statement: All relevant data are within the paper and its [Supporting Information](#) files.

Funding: The research in the laboratory of Joachim Denner at the Robert Koch Institute and the Institute of Virology was supported by the Deutsche Forschungsgemeinschaft, TRR127.

Competing interests: The authors have declared that no competing interests exist.

also found in unaffected animals, a multifactorial cause of DPS is suggested. However, elimination of the viruses from GöMPs may prevent DPS.

Introduction

Dippity Pig Syndrome (DPS) is a common clinical term for clinical signs that may be diagnosed as acute dermatitis or erythema multiforme [1–10]. The affected animals show acute red, exudating lesions that develop characteristically across the spine. These lesions are painful, evidenced by arching of the back (dipping), and sensitivity to touch. Clinical signs range from the pigs being visibly uncomfortable (e.g. by pacing, not resting), to showing obvious signs of pain, with arching of the back and vocalizing. The onset of clinical signs is often sudden, developing within hours or even minutes. The lesions on the back appear wet with exudation, showing fluid running down the sides in addition to erythema. By the second day, the lesions are typically covered with crust and are in the healing phase. The syndrome is self-limiting (but should always be pain treated), and the lesions will heal in a relatively short period of time (a few days to 2 weeks) with no scarring. In Göttingen minipigs, the syndrome is recognized in all age groups, whereas in potbelly pigs it has been described as more commonly affecting pigs less than one year old [1–6].

In human medicine, erythema multiforme is characterized as a polymorphous erythematous rash confined to the skin [11]. It is considered to be a hyperergic mucocutaneous immune-mediated reaction to infections. In humans, herpes simplex virus (HSV), a human alphaherpesvirus, also called human herpesvirus (HHV), is usually the causative agent in patients with erythema multiforme minus, with HSV-1 (HHV-1) more common than HSV-2 (HHV-2). These viruses are also the cause in the majority of adults suffering from erythema multiforme majus that is characterized by typical target lesions on the extremities. In rare cases erythema multiforme in adults is caused by another herpesvirus, varicella zoster virus (VZV, human herpesvirus 3, HHV-3, or human alphaherpesvirus 3) [12]. In children, adolescents and young adults, a large percentage of erythema multiforme major cases is caused by *Mycoplasma pneumoniae*; here, the lesions are usually atypical and predominantly occur on the body [13]. Other authors think that human erythema multiforme is an acute, immune-mediated condition characterized by distinctive lesions of the skin [14].

Recently, commercial breeding pigs suffering from a syndrome similar to erythema multiforme were analyzed [15, 16]. The animals showed red skin areas, and the disease was acute, self-limiting and often associated with anorexia, fever and respiratory problems. Blood and skin samples were investigated. When screened for different porcine viruses using sensitive methods developed for screening of donor pigs and recipients in xenotransplantation, PLHV-1 was found in affected skin areas of five animals, PLHV-2 was found in one animal and PLHV-3 in four animals. Neither PCMV/PRV, nor PCV1-4 were found in the affected skin. In the blood of these animals PLHV-1 was present only in two animals, indicating that replication is mainly ongoing in the affected skin. PLHV-2, PCV2 and PCV3 were found in the blood of one animal. Noteworthy, in the blood of one animal four different viruses (PLHV-1, PLHV-2, PCV2 and PCV3) were found simultaneously. All animals were positive for PERV-C, but recombinant PERV-A/C was not found [16].

The cause of DPS in minipigs is not known. It is thought that stress may be an important contributing factor [17]. A correlation between DPS and exposure of the animal to the sun has also been considered [9]. DPS can occur as a single, one-time event, or an individual pig can

suffer multiple rashes over time. It occurs most often in young pigs—between 4 months and 4 years, and is seen more rarely in older pigs, even though they may have been affected as younger piglets [9]. Dipping or temporary loss of use of hind legs were observed, but DPS usually does not affect front legs. The diseased animals recover within 2–4 days without medical intervention, however, affected minipigs should always be treated for pain [10].

Some believe that DPS and erythema multiforme are one and the same, whereas others suggest that DPS is only similar to erythema multiforme that has long been recognized in commercial pigs [15, 18–20]. It is unclear whether pigs drop their hind end due to the severe pain inflicted by the condition, or whether a possible causative agent also affects the spinal cord motoric nerves of the hind limbs [10].

Although pig and veterinary associations informed in detail about DPS [7–10], there are only very few scientific publications investigating cases of DPS [1–6, 17] and these publications usually only include a short description of the disease. The literature describing erythema multiforme in commercial breeding pig herds is also rare [15, 16]. Since DPS is found in minipigs bred for biomedical purposes [21, 22], there is a great interest to analyze the cause of this disease in order to prevent it effectively [17]. Among other studies, GöMPs have been used as donors in a preclinical xenotransplantation trial transplanting islet cells into non-human primates [23] and it is planned to use GöMPs for pig islet cell transplantation trials in Germany. GöMPs from the Ellegaard Göttingen Minipigs A/S are well studied concerning occurrence of viruses and other microorganisms. They were found free of 89 microorganisms, with very few animals where PCMV/PRV and HEV were found [23–25]. Here we present the results of the first virological and histological studies on GöMPs suffering from DPS.

Methods

Animals and sampling

For the virological screening of pigs suffering from DPS, samples were collected from eight GöMPs and sent to the Robert Koch Institute (RKI), Berlin, or later to the Institute of Virology at the Free University (FU), also in Berlin, Germany. The sample panel included whole heparin-, or EDTA-blood, plasma, serum, several organ samples (liver, spleen, stomach, sternum) and skin punches. Skin punches of individual minipigs were taken from three different regions: Affected, exudative skin (hereinafter referred to as “skin A”), border between red-discolored skin and unaffected skin (“skin B”) and skin not affected (“skin C”) (Fig 1). Blue

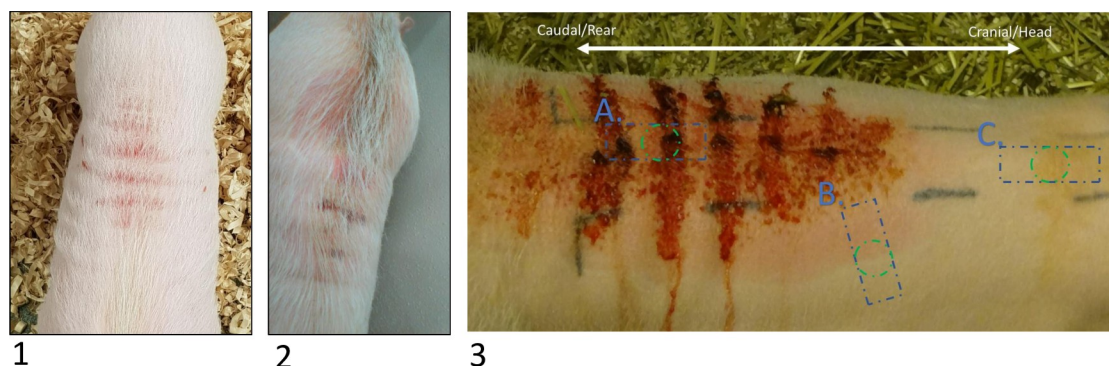

Fig 1. Lower back of GöMPs with acute dippity pig syndrome. Pigs are suffering from red exudative skin alterations exemplary displayed in minipig # 8 (1, 2) and another minipig (3). Samples from different skin areas were included in the virological analyses: Affected skin (A), intermediate skin (B) and unaffected skin (C). Blue squares indicate excisional biopsy, green circles indicate punch biopsy.

<https://doi.org/10.1371/journal.pone.0281521.g001>

rectangles in Fig 1 indicate the collected sample if the animal was terminated and a large skin sample was taken, whereas the green circle indicates smaller biopsies from animals not terminated.

Organs (liver, spleen, stomach, sternum) and skin samples from pig # 1 and skin samples from pig # 2 were obtained as formalin-fixed, paraffin-embedded (FFPE) tissue sections. Samples from all pigs suffering from DPS were collected either in the acute phase of the DPS or during the healing phase. In addition, blood samples from one pig (# 4) which showed no clinical signs, but was housed close to the affected animal # 1, were also studied. No skin samples were obtained from this animal. Additional unaffected GöMPs from Ellegaard Göttingen Minipigs A/S and from the Göttingen University had been screened in the past [24–29].

Isolation and stimulation of peripheral blood mononuclear cells (PBMCs)

Ethylendiamintetraacetat-treated blood (EDTA-blood) from minipigs # 2 and # 3 was dispensed upon 5 ml Pancoll human (PAN-Biotech GmbH, Aidenbach, Germany) and centrifuged at 900 x g for 21 minutes to isolate PBMCs. They were harvested and washed twice with phosphate buffered saline (PBS) by centrifugation at 350 x g for 10 minutes. 1×10^6 PBMCs per sample were seeded in 12-well plates with 2 ml Roswell Park Memorial Institute medium (RPMI-1640, PAN-Biotech GmbH, Aidenbach, Germany) and stimulated with 2.4 µg/ml phytohemagglutinin-L (PHA-L) solution (500 x) (Invitrogen, Waltham, MA, USA) for five days. Both, PHA-L stimulated and non-stimulated PBMCs were stored at -20°C for later processing.

Nucleic acid extraction from blood, PBMCs and frozen tissues

At the RKI, DNA was extracted from sera, blood or PBMCs from minipigs # 6, # 7 and # 8 using different DNA extraction kits: DNeasy Blood and Tissue kit (Qiagen GmbH, Hilden, Germany), and NucleoSpin Virus (Macherey-Nagel, Düren, Germany). DNA was quantified and the 260 nm/280 nm ratio was determined using a NanoDrop ND-1000 (Thermo Fisher Scientific Inc., Worcester, MA, USA) as described previously [25].

At the Institute of Virology, Free University Berlin, DNA and RNA extraction from minipigs # 1, # 2, # 3 and # 5, was performed as follows: Frozen heparin blood was centrifuged at 300 x g for 10 minutes. DNA of the cell pellet was extracted using the Invisorb Spin Universal Kit (Invitek Molecular GmbH, Berlin, Germany) and RNA was extracted using the QIAamp RNA Blood Mini Kit (Qiagen, Hilden, Germany) according to the manufacturer's instructions. The purified PBMCs and approximately 20 mg of the frozen tissue samples were transferred to innuSPEED Lysis Tubes (Analytik Jena, Jena, Germany) and homogenized twice for 20 seconds with the MP Biomedicals FastPrep-24. DNA and RNA extraction of the homogenized PBMCs as well as the DNA of the homogenized tissues were performed using the innuPREP Virus DNA/ RNA Kit (Analytik Jena, Jena, Germany). RNA extraction from the homogenized tissues was carried out using the RNeasy Lipid Tissue Min Kit (Qiagen, Hilden, Germany).

Nucleic acid extraction from formalin-fixed paraffin-embedded tissue (FFPE) embedded tissue sections

The QIAamp DNA FFPE Tissue Kit (Qiagen, Hilden, Germany) was used for the DNA extraction of FFPE embedded tissue sections, while RNeasy DSP FFPE Kit was used for RNA extraction of these samples. All protocols were carried out according to the manufacturer's recommendations.

Nucleic acid extraction from skin samples

Prior to extraction, the skin was cut into small pieces, transferred to a mix of collagenase (final concentration 125 U/ml, Sigma-Aldrich, St. Louis, MO, USA) and hyaluronidase (final concentration 100 U/ml, Sigma-Aldrich, St. Louis, MO, USA) and incubated for 30 minutes at 37°C and shaking at 500 rpm as recommended by Reimann et al. [30]. After centrifugation for 5 minutes at 1.000 x g, the sample was further processed for nucleic acid extraction. For DNA extraction, DNeasy Blood and Tissue Kit (Qiagen, Hilden, Germany) was used according to the manufacturer's instructions. To extract the RNA of the pre-incubated samples, the RNeasy Lipid Tissue Mini Kit (Qiagen, Hilden, Germany) was applied and a DNase digestion was carried out by using the RNase-Free DNase Set (Qiagen, Hilden, Germany).

Selection of the porcine viruses to be tested for

Sensitive detection methods have been developed for use in the virological screening of genetically modified donor pigs generated for xenotransplantation as well as screening of the corresponding non-human primate transplant recipients [31]. These methods were also used to screen for viruses in GöMPs as these may serve as donor animals for islet cell transplantation into human diabetic recipients [23–29, 32]. Other pig breeds such as the Aachen minipigs [33, 34], the Mini-LEWE minipigs [35] and Greek pigs with erythema multiforme [16] were analyzed using these methods. The rationale for the selection of these so-called xenotransplantation-relevant porcine viruses [31] was among others the fact that HEV is indeed a well-known zoonotic virus [36] and PCMV/PRV has been shown to significantly reduce the survival time of pig xenotransplants in non-human primates [37–39]. PCMV/PRV was also transmitted in the first transplantation of a pig heart into a patient in Baltimore [40, 41] and it certainly contributed to the death of the patient since the clinical signs observed in the patient were the same as observed in baboons which received a PCMV/PRV-positive heart [37].

Real-time reverse transcriptase PCR (real-time RT-PCR) for the detection of HEV

Real-time reverse transcriptase-PCR based on TaqMan technology as described by Jothikumar et al. [42] was carried out to detect hepatitis E virus (HEV). All real-time RT-PCR reactions were prepared in a reaction volume of 16 µl using SensiFAST Probe No-ROX One-Step Kit (Meridian Bioscience, Cincinnati, OH, USA) plus 4 µl template RNA. The experiments were applied as duplex real-time RT-PCRs, thus detecting HEV and an internal control (Influenza A-RNA) per sample [35]. The real-time RT-PCR was performed with the qTOWER³ G qPCR cyclers (Analytik Jena, Jena, Germany) applying a temperature-time profile that consists of a reverse transcriptase step of 30 minutes at 50°C, followed by an activation step of 15 minutes at 95°C and 45 cycles comprising a step of 10 seconds at 95°C, followed by a step of 20 seconds at 55°C and 15 seconds at 72°C.

Real-time PCR for the detection of DNA viruses

TaqMan based real-time PCRs were performed to detect PCMV/PRV [43], PLHV-1, PLHV-2, PLHV-3 [44], PCV1, PCV2, PCV3, PCV4 [45, 46] and PPV1 [47] as described previously. PCR detecting the Torque Teno sus viruses 1 and 2 (TTSuV1 and TTSuV2) was established according to [48]. Sequences of the primers and probes are listed in Table 1. All protocols were performed using the SensiFAST Probe No-ROX kit (Meridian Bioscience, Cincinnati, OH, USA) in a reaction volume of 16 µl plus 4 µl of DNA template. Real-time PCRs were carried out as duplex PCRs that simultaneously indicate the gene of interest and porcine

Table 1. Oligonucleotides for the primers and probes used in this study.

PCR Assay	Primer/Probe	Sequence 5'-3'	Amplicon (Base Pair)	Reference
HEV	JVHEV-Fwd	GGT GGT TTC TGG GGT GAC	70	Jothikumar et al. 2006 [42]
	JVHEV-Rev	AGG GGT TGG TTG GAT GAA		
	JVHEV-Probe	6FAM-TGA TTC TCA GCC CTT CGC-BHQ		
PCMV	PCMV-Fwd	ACT TCG TCG CAG CTC ATC TGA	63	Mueller et al. 2002, modified [43]
	PCMV-Rev	GTT CTG GGA TTC CGA GGT TG		
	PCMV-Probe	6FAM-CAG GGC GGC GGT CGA GCT C-BHQ		
PLHV-1	PLHV-1 (1125)-Fwd	CTC ACC TCC AAA TAC AGC GA	73	Chmielewicz et al. 2003 [44]
	PLHV-1 (1125)-Rev	GCT TGA ATC GTG TGT TCC ATA G		
	PLHV-1 (1125)-Probe	6FAM-CTG GTC TAC TGA ATC GCC GCT AAC AG-TAMRA		
PLHV-2	PLHV-2 (1155)-Fwd	GTC ACC TGC AAA TAC ACA GG	74	Chmielewicz et al. 2003 [44]
	PLHV-2 (1155)-Rev	GGC TTG AAT CGT ATG TTC CAT AT		
	PLHV-2 (1155)-Probe	6FAM-CTG GTC TAC TGA AGC GCT GCC AAT AG-TAMRA		
PLVH-3	PLHV-3 (210s)-Fwd	AAC AGC GCC AGA AAA AAA GG	66	McMahon et al. 2006 [49]
	PLHV-3 (210as)-Rev	GGA AAG GTA GAA GGT GAA CCA TAA AA		
	PLHV-3 (210)-Probe	6-FAM CCA AAG AGG AAA ATC-MGB		
PCV1	PCV1 (F2020)-Fwd	AAC CCC ATA AGA GGT GGG TGT T	129	Chen et al. 2021, modified [45]
	PCV1 (F2020)-Rev	TTC TAC CCT CTT CCA AAC CTT CCT		
	PCV1 (F2020)-Probe	6FAM-TCC GAG GAG GAG AAA AAC AAA ATA CGG GA-BHQ1		
PCV2	PCV2 (F2020)-Fwd	CTG AGT CTT TTT TAT CAC TTC GTA ATG GT	146	Chen et al. 2021, modified [45]
	PCV2 (F2020)-Rev	ACT GCG TTC GAA AAC AGT ATA TAC GA		
	PCV2 (F2020)-Probe	6FAM-TTA AGT GGG GGG TCT TTA AGA TTA AAT TCT CTG AAT TGT-TAMRA		
PCV3	PCV3-Fwd	AGT GCT CCC CAT TGA ACG	135	Palinski et al. 2017 [46]
	PCV3-Rev	ACA CAG CCG TTA CTT CAC		
	PCV3-Probe	6FAM-ACC CCA TGG CTC AAC ACA TAT GAC C-BHQ1		
PCV4	PCV4 (F2020)-Fwd	ATT ATT AAA CAG ACT TTA TTT GTG TCA TCA CTT	103	Chen et al. 2021 [45]
	PCV4 (F2020)-Rev	ACA GGG ATA ATG CGT AGT GAT CAC T		
	PCV4 (F2020)-Probe	6FAM-ATA CTA CAC TTG ATC TTA GCC AAA AGG CTC GTT GA-BHQ1		
PPV1	PPV1-Fwd	CAG AAT CAG CAA CCT CAC CA	106	Opriessnig et al. 2011 [47]
	PPV1-Rev	GCT GCT GGT GTG TAT GGA AG		
	PPV1-Probe	6FAM-TGC AAG CTT/ZEN/AAT GGT CGC ACT AGA CA-BHQ1		
TTSuV1	TTSuV-Fwd	CGA ATG GCT GAG TTT ATG CC	95	Xiao et al. 2012, modified [48]
	TTSuV-Rev	GAT AGG CCC CTT GAC TCC G		
	TTSuV1-Probe	6FAM-AACTGTCTA/ZEN/GCGACTGGGCGGGT-3IABkFQ		
TTSuV2	TTSuV-Fwd	CGA ATG GCT GAG TTT ATG CC	105	Xiao et al. 2012, modified [48]
	TTSuV-Rev	GAT AGG CCC CTT GAC TCC G		
	TTSuV2-Probe	6FAM- AAC AGA GCT/ZEN/GAG TGT CTA ACC GCC TG-3IABkFQ		
PERVpol	PERVpol-Fwd	CGA CTG CCC CAA GGG TTC AA	236	Yang et al. 2015 [52]
	PERVpol-Rev	TCT CTC CTG CAA ATC TGG GCC		
	PERVpol-Probe	6FAM-CAC GTA CTG GAG GAG GGT CAC CTG-BHQ1		
PERV-C	PERV-envC-Fwd	CTG ACC TGG ATT AGA ACT GG	281	Takeuchi et al. 1998 [50]
	PERV-envC-Rev	ATG TTA GAG GAT GGT CCT GG		
	PERV-envC-Probe	6FAM-CTC TAA CAT AAC TTC TGG ATC AGA CCC-BHQ1		
PERV-A/C short	PERV-A env VRBF-Fwd	CCT ACC AGT TAT AAT CAA TTT AAT TAT GGC	345	Dieckhoff et al. 2009 [80]
	PERV-C-Rev	TAT GTT AGA GGA TGG TCC TGG TC		

(Continued)

Table 1. (Continued)

PCR Assay	Primer/Probe	Sequence 5'-3'	Amplicon (Base Pair)	Reference
PERV-A/C long	PERV-A env VRBF-Fwd	CCT ACC AGT TAT AAT CAA TTT AAT TAT GGC	1266	Wood et al. 2004 [51]
	PERV-C env TMR-Rev	CTC AAA CCA CCC TTG AGT AGT TTC C		
pGAPDH	pGAPDH-Fwd	ACA TGG CCT CCA AGG AGT AAG A	106	Duvigneau et al. 2005 [81]
	pGAPDH-Rev	GAT CGA GTT GGG GCT GTG ACT		
	pGAPDH-Probe	HEX-CCA CCA ACC CCA GCA AGA G-BHQ1		
Flu-A (NA)	NG05 NA-Fwd	CTG GAC TAG TGG GAG CAT CA	93	Groenke 2019, modified [82]
	NG06 NA-Rev	ATG GTG AAC GGC AAC TCA G		
	NG07 NA-Probe	HEX-CAC CGT CTG GCC AAG ACC AAT C-BHQ1		

HEV, hepatitis E virus; PCMV/PRV; porcine cytomegalovirus/porcine roseolovirus; PLHV-1, -2, -3, porcine lymphotropic herpesvirus -1, -2, -3; PCV1, 2, 3, 4, porcine circovirus 1, 2, 3, 4; PPV1, porcine parvovirus 1; TTSuV1, 2, Torque teno sus virus 1, 2; PERV, porcine endogenous retrovirus; pGAPDH, porcine glyceraldehyde 3-phosphate dehydrogenase; Flu-A (NA), influenza virus A, neuraminidase; Fwd, forward primer, Rev, reverse primer.

<https://doi.org/10.1371/journal.pone.0281521.t001>

glyceraldehyde-3-phosphate-dehydrogenase (pGAPDH) as internal control for each sample. Real-time PCR reactions were carried out with a qTOWER³ G qPCR cycler (Analytik Jena, Jena, Germany) and the real-time PCR conditions for the detection of PCMV/PRV, PCV1, PCV4, PLHV-1 and PPV1 were applied as previously described [16]. An adapted PCR-time profile for PCV3 started with an activation step of 5 minutes at 95°C, followed by 40 cycles comprising a denaturation step of 15 seconds at 95°C, an annealing step of 60 seconds at 56°C and an extension step of 30 seconds at 72°C. The temperature-time profiles for TTSuV1 and TTSuV2 were set as follows: 2 minutes at 50°C (activation step), 10 minutes at 95°C (denaturation step), followed by 45 cycles of 15 seconds at 60°C (annealing step) and 60 seconds at 60°C (elongation step).

Real-time RT-PCR for the detection of PLHV-3 mRNA

The real-time RT-PCR was carried out according to McMahon et al. [49]. All reactions were prepared in a volume of 16 µl using SensiFAST Probe No-ROX One-Step Kit (Meridian Bioscience, Cincinnati, OH, USA) plus 4 µl template RNA. Experiments were performed as duplex real-time RT-PCR, thus detecting PLHV-3 and an internal Influenza A-RNA control as described [35]. Real-time RT-PCR was performed with a qTOWER³ G qPCR cycler (Analytik Jena, Jena, Germany) applying a temperature-time profile that consists of a reverse transcriptase step of 30 minutes at 50°C, followed by an activation step of 10 minutes at 90°C and 45 cycles comprising a step of 30 seconds at 90°C, followed by a step of annealing and extension of 30 seconds at 59°C.

PCR and RT-real-time PCR for the detection of porcine endogenous retroviruses (PERVs)

A PERV-C specific real-time PCR based on TaqMan technology [50] was carried out using the SensiFast Probe No-ROX kit (Meridian Bioscience, Cincinnati, OH, USA). Real-time PCR was set in 16 µl approach plus 4 µl DNA template. The PCR run was performed with a qTOWER³ G qPCR cycler (Analytik Jena, Jena, Germany) as follows: Inactivation step at 95°C for 2 minutes followed by 45 cycles comprising a denaturation step at 95°C for 15 seconds and a

combined annealing-extension step at 54°C for 30 seconds. The fluorescence signals were measured at the combined annealing-extension step.

A conventional PCR to determine the presence of human-tropic PERV-A/C, was set up using two primer pairs comprising different amplicon lengths (Table 1) [51]. The PERV-A/C short primer mix detects an amplicon of 345 base pairs (bp) length, while the PERV-A/C long primer mix detects an amplicon of 1266 bp length (Table 1). Both conventional PCRs were carried out with AmpliTaq DNA Polymerase (Applied Biosystems, Waltham, MA, USA) and were set up with a Biometra TRIO cycler (Analytik Jena, Jena, Germany). The PCR approach for the short amplicon size was applied with the following temperature-time profile: 95°C for 10 minutes (activation step), followed by 45 cycles of 95°C for 15 seconds (denaturation), 55°C for 30 seconds (annealing) and 72°C for 30 seconds (extension) and a final single cycle of 72°C for 5 minutes. The same temperature-time profile was used for the detection of the long amplicon size, only the time for the extension step was extended by 90 seconds.

A real-time PCR using primers and probe located in the polymerase gene was carried out for the expression of PERV [52]. The PCR mix was set up with the SensiFAST Probe No-ROX One-Step Kit (Meridian Bioscience, Cincinnati, OH, USA) and reaction was carried out with a qTOWER³ G qPCR cycler (Analytik Jena, Jena, Germany). The temperature-time conditions were as follows: 50°C at 30 minutes, 95°C for 5 minutes, 45 cycles of 95°C for 15 seconds, 58°C for 30 seconds and 72°C for 30 seconds.

Western blot analysis to detect antibodies against PCMV/PRV

Western blot analysis was performed as previously described [53, 54]. Briefly, the immunodominant C-terminal fragment R2 of the gB protein of PCMV/PRV was used as antigen [26]. The R2 fragment of the gB of PCMV/PRV was expressed in *E. coli* BL21 cells using the pET16b vector encoding PCMV-R2 as described in detail [54]. Bacteria were induced with 1 mM isopropyl- β -D-1-thiogalactopyranoside (Roth, Karlsruhe, Germany), harvested, and dissolved in 10 mL 8 M urea, 0.5 M NaCl, 15 mM imidazole, 20 mM Tris pH 7.5. After centrifugation the supernatant was applied to a HisTrap HP column connected to an Äkta Prime Plus system (both GE Healthcare, Chicago, Illinois, USA), and eluted after washing using 500 mM imidazole, 6 M urea, 0.5 M NaCl, 20 mM Tris pH 7.5. Purified R2 protein was characterized by sodium dodecylsulfate polyacrylamide gel electrophoresis (SDS-PAGE). The protein was dissolved in sample buffer (375 mM Tris-HCl, 60% glycerol, 12% SDS, 0.6 M DTT, 0.06% bromophenol blue) and denatured for 5 min at 95°C prior to electrophoresis. SDS PAGE was run in a Mini-Protean Tetra Vertical Electrophoresis Cell (Bio-Rad Laboratories, Inc., Hercules, CA, USA) using a 17% polyacrylamide gel and the PageRuler prestained protein ladder (Thermo Fisher Scientific, Waltham, USA). The protein was transferred for 100 min to a polyvinylidene fluoride membrane (ROTI PVDF, 8989.1, Roth, Karlsruhe, Germany) by electroblotting (100 mA) using the electroblotting device of peqlab Biotechnologie GmbH. After electroblotting the membrane was blocked for 1 h at 4°C in PBS with 5% non-fat dry milk powder (Roth, Karlsruhe, Germany) and 0.05% Tween 20 (Roth, Karlsruhe, Germany) (PBS-T) (blocking buffer). The membrane was cut into strips and incubated over night at 4°C with diluted sera (1:150) in blocking buffer. Afterwards, washing was performed with 0.05% PBS-T three times for 10 minutes each. Polyclonal goat anti-pig immunoglobulin G (IgG) Fc Secondary Antibody HRP (Invitrogen by Thermo Fisher Scientific, Waltham, USA) was diluted 1:15.000 in blocking buffer and strips were incubated for 1 h at room temperature, followed by three washing steps for 10 minutes each. The signal was detected after 5 min incubation with ECL Western Blotting Substrate (Cytiva, Amersham) with a FUSION-SL 3500 WL imaging device (peqlab Biotechnologie GmbH).

Next generation sequencing (NGS)

To further investigate the possible causative agent of the DPS in minipigs, two skin punches (skin A and skin C) of approximately 1 cm in diameter from pig # 3 were sent to Anicon Labor GmbH (Höltinghausen, Germany) for metagenomic analysis on an Illumina platform including an rRNA depletion in advance. Bioinformatic data analyzes were also provided by Anicon Labor GmbH (Höltinghausen, Germany).

Electron microscopy

Ultrathin section electron microscopy of skin samples was performed as described by Laue [55].

Processing of histopathological tissue samples and light microscopic evaluation

Tissue samples for light microscopy were fixed in phosphate buffered neutral 4% formaldehyde. After fixation, samples were trimmed and processed and the specimens were embedded in paraffin and cut at a nominal thickness of approximately 5 µm, stained with haematoxylin and eosin, and examined under a light microscope. Samples for microscopic evaluation were obtained on different days in relation to appearance of clinical signs. Samples from six minipigs # 1 # 2, # 3, # 5, # 6, and # 9 were taken on the same day as lesions appeared, and samples from pig # 7 were taken 16 days after lesions appeared.

Ethics statement

At all facilities the samples were collected specifically for the study. At Marshall BioResources the samples were collected by trained staff according to their internal Institutional Animal Care and Use Committee (IACUC) approved, standard Blood Collection Standard Operating Procedure (SOP). At Scantox and Ellegaard Göttingen Minipigs blood samples were collected by skilled, educated animal technicians. Skin and organ samples from terminated animals were sampled by a skilled, educated histolab technician. Skin samples collected from anesthetized animals were collected by a veterinarian. At Marshall an individual review by IACUC for the blood sample collection from the sow at Marshall BioResources was not required because the standard Blood Collection Procedure is approved through the local IACUC. The Attending Vet was consulted. At Scantox the procedures performed were all covered by the animal license granted by the Danish Animal Experiments Inspectorate, Ministry of Food, Agriculture and Fisheries in Denmark who is responsible for granting the licenses to perform animal experimental work. For animals processed before 14-03-2022 the license number was: 2015-15-0201-00713. As of 14-03-2022 the license number is 2021-15-0201-00959. At Ellegaard Göttingen Minipigs the procedures performed are all also covered by animal license granted by the Danish Animal Experiments Inspectorate, Ministry of Food, Agriculture and Fisheries in Denmark. For animals processed before February 2022 the license number was: 2017-15-0201-01202 and as of March 2022 the license number is 2022-15-0201-01167.

Results

Clinical signs and rare occurrence

Eight Göttingen Minipigs (GöMP) of different sex, age and parameters of housing, vaccination and other with DPS and one animal without signs of disease were analyzed (S1 Table). Clinical signs, macroscopic and histopathological findings are shown in S2 Table. The skin from

Table 2. Dippity pig syndrome cases in GöMP from Marshall.

Year	Customer	Cases
2018	1	Reports of increasing numbers of Erythema multiforme, since 2015
2019	2	May: 3 pigs from 3 different orders* June: 7 cases from 5 different orders
	3	6/46 animals (4 control animals, 5 mild cases), 1 month after arrival
2020	4	4/48, 5 months after arrival, 3 animals resolved in 2–3 days
	Marshall facility	One case: pregnant sow 2 weeks pre-partum

*orders from the indicated customers

<https://doi.org/10.1371/journal.pone.0281521.t002>

affected and unaffected animals was examined microscopically. Skin samples from the affected animals included samples from skin showing lesions and samples from unaffected, normal skin. In addition, skin from unaffected animals was examined regularly. In previous studies approximately 40 unaffected GöMPs were screened for different viruses without testing skin samples [23–29]. Affected animals included both male and female GöMPs. Most affected animals showed acute parallel lesions with exudate on the dorsal spine, arching of the back (dipping), for some minipigs vocalization and sensitivity to touch was observed. The lesions and other features of the dippity syndrome appeared usually suddenly (e.g., within 2 hours) and lasted several hours up to several days. The example of the occurrence of GöMPs at the Marshall facility and at their customers shows how seldom the syndrome was observed, which in the beginning was even classified as erythema multiforme (Table 2). However, underreporting cannot be excluded.

Histology

Histological examination revealed significant changes in the skin of the affected animals (Fig 2). In general, the lesions from the skin samples collected at the same day were characterized by an acute necrotizing inflammation, including epidermal necrosis, epidermal intra-/

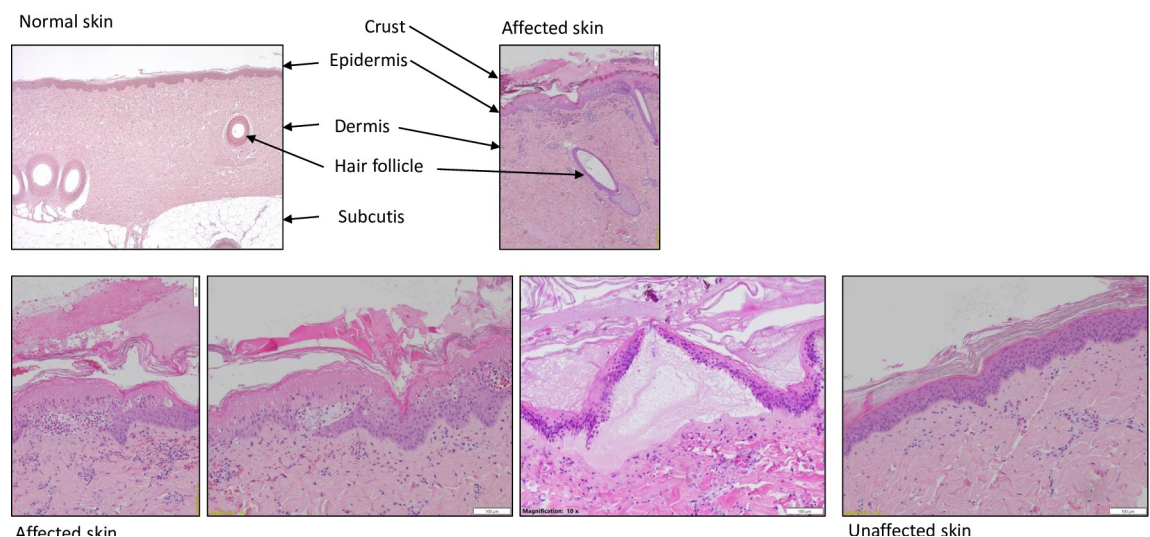

Fig 2. Histological analyses of normal, affected and neighboring unaffected skin. The pictures in the upper row had a magnification of 4x objective, that in the lower row of 10x objective.

<https://doi.org/10.1371/journal.pone.0281521.g002>

extracellular edema, epidermal/subepidermal inflammatory cell infiltration (dominated by neutrophilic granulocytes) and vesicle/vesico-pustular formation. Occasionally, superficial crust and subepidermal haemorrhage and congestion of blood vessels were also seen. No bacteria were seen in any of the affected skin samples nor were any intracellular (intranuclear or intracytoplasmic) inclusion bodies reported in the epithelial cell of the epidermis. Normal skin sampled from the affected animals and from other animals did not show any pathological findings at the microscopic examination.

In detail, in the affected skin of pig # 2, lesions were comprised by an acute inflammatory reaction, including epidermal necrosis, subepidermal edema, subepidermal infiltration of neutrophilic granulocytes and vesicle formation. Inflammatory lesions in affected skin of pig # 9 also represented acute lesions, with epidermal necrosis, infiltration of mixed inflammatory cells (mainly granulocytes) in the epidermis or subepidermally, hemorrhage, intraepidermal pustule formation and subepidermal vesicles. Interstitial edema (spongiosis) was seen in the epidermis. Lesions in the affected skin of pig # 1 were seen at the subepidermal/epidermal junction. Microscopic findings showed acute lesions, characterized by epidermal necrosis, epidermal interstitial edema (spongiosis), hemorrhage/congestion of blood vessels in the dermis, subepidermal vesicle formation and low-grade infiltrations of inflammatory cells (dominated by granulocytes). Lesions were seen at the subepidermal/epidermal junction. Lesions in the affected skin of pig # 6 were also acute and characterized by epidermal necrosis, epidermal interstitial edema (spongiosis) subepidermal infiltration of mixed inflammatory cells (dominated by granulocytes), hemorrhage/congestion of blood vessels in papillary dermis and subepidermal/dermal vesicle formation.

Normal skin sampled from the affected animals did not show any pathological findings at the microscopic examination.

Skin was additionally sampled from one minipig (# 7) showing clinical signs of DPS 16 days prior to sampling. In the skin examined from this minipig, only parakeratotic hyperkeratosis was observed, consistent with healing of the lesions.

No virus particles detected by electron microscopy

When an ultrathin section electron microscopy of skin samples was performed as described previously [55], no virus particles were detected, neither in the affected skin, nor in the unaffected skin.

Screening for porcine herpesviruses (PCMV/PRV and PLHV)

First, four porcine herpesviruses were included in the screening program, as erythema multiforme in humans is in many cases associated with a herpes simplex virus [11]. PCMV/PRV was detected in two minipigs, minipig # 1 (liver, spleen and skin A, B, C) and in minipig # 2 (skin C). All other affected minipigs and the unaffected minipig were negative for PCMV/PRV (Fig 3, S3 Table). In minipig # 3 PCMV/PRV was not detected in PBMCs, even not after stimulation with the T-cell mitogen phytohemagglutinin (PHA), but it was detected in the liver, in all four liver lobes.

Pig # 5 is the most thoroughly analyzed animal. From this animal sufficient material of the affected skin and different organs was available to perform all tests. In this animal, PLHV-3 was detected in the affected skin, in the border skin and in the unaffected skin and in other tissues (Table 3), suggesting that the virus was present also in all tissues of the animal. It was the only virus detected in this animal. It is important to note that PLHV-3 was not tested in some other animals with DPS due to the lack of sufficient material (S3 Table). All pigs were negative for PLHV-1, -2, and -4 (S3 Table). A summary of the results is given in Table 4.

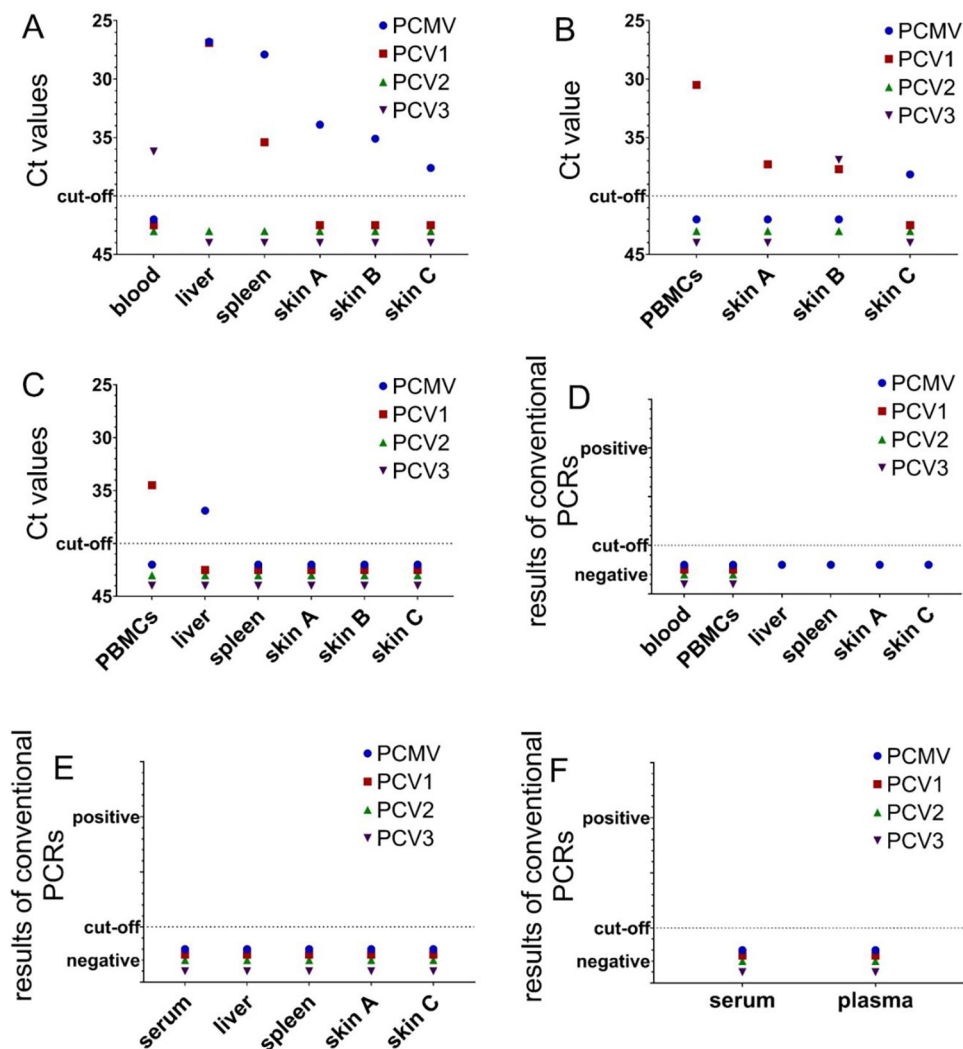

Fig 3. PCR results of the screening of six Göttingen Minipigs. Porcine viruses (PCMV, PCV1, PCV2, PCV3) were detected by real-time PCR and expressed as ct value (A-C) and conventional PCR expressed as detected/nondetected (D-F) in six minipigs suffering from dippity pig syndrome: pig # 1 (A), pig # 2 (B), pig # 3 (C) and pig # 7 (E), pig # 8 (F), whereas pig # 4 (C) did not show any clinical signs.

<https://doi.org/10.1371/journal.pone.0281521.g003>

Since PCMV/PRV is a herpesvirus capable of virus latency, analyses using PCR is not sufficient to detect the virus [54]. Therefore, serum and plasma from pig # 5 was tested in a Western blot assay for antibodies against PCMV/PRV, the result was negative (Fig 4).

Expression of PLHV-3

Since PLHV-3 was the only virus found in minipig # 5 by real-time PCR (Table 3), its expression was analyzed using a real-time RT-PCR. Neither in the affected skin, nor in the unaffected skin, nor in the border skin, nor in liver lobes, nor in the spleen mRNA PLHV-3 was found (not shown). This indicates that the virus is present in the animal, but it is expressed only below the detection limit of the used method.

Table 3. Screening for pig viruses in pig # 5.

Tissue	PCMV/ PRV	PLHV-1	PLHV-2	PLHV-3	PPV-1	PCV1	PCV2	PCV3	PCV4	PERVs	PERV-C	PERV-A/ C	HEV
	Real-time PCR	Real-time PCR	Real-time PCR	Real-time PCR	Real-time PCR	Real-time PCR	Real-time PCR	Real-time PCR	Real-time PCR	Real-time PCR	PCR	PCR	Real-time RT-PCR
skin-affected area (SKA/A)	No ct	No ct	No ct	35.31	No ct	No ct	No ct	No ct	No ct	12.23	yes	no	No ct
skin non-affected area (SKNA/C)	No ct	No ct	No ct	37	No ct	No ct	No ct	No ct	No ct	12.97	yes	no	No ct
skin border between affected and non-affected area (SKB/B)	No ct	No ct	No ct	38.43	No ct	No ct	No ct	No ct	No ct	13.15	yes	no	No ct
Liver, left lateral lobe (LLL)	No ct	No ct	No ct	37.23	No ct	No ct	No ct	No ct	No ct	nt	yes	no	No ct
Liver, left medial lobe (LML)	No ct	No ct	No ct	37.31	No ct	No ct	No ct	No ct	No ct	nt	yes	no	No ct
Liver, right medial lobe (RML)	No ct	No ct	No ct	39.65	No ct	No ct	No ct	No ct	No ct	nt	yes	no	No ct
Liver, right lateral lobe (RLL)	No ct	No ct	No ct	39.14	No ct	No ct	No ct	No ct	No ct	nt	yes	no	No ct
Liver, caudate lobe (CAL)	No ct	No ct	No ct	38.61	No ct	No ct	No ct	No ct	No ct	nt	yes	no	No ct
Spleen (SPL)	No ct	No ct	No ct	36.25	No ct	No ct	No ct	No ct	No ct	nt	yes	no	No ct

PCMV/PRV; porcine cytomegalovirus/porcine roseolovirus; PLHV-1, -2, -3, porcine lymphotropic herpesvirus -1, -2, -3; PPV1, porcine parvovirus 1; PCV1, 2, 3, 4, porcine circovirus 1, 2, 3, 4; PERV, porcine endogenous retrovirus; HEV, hepatitis E virus; nt, not tested, endogenous virus, present in all cells.

<https://doi.org/10.1371/journal.pone.0281521.t003>

Screening for potentially zoonotic (HEV, SARS-CoV-2) and several other porcine viruses (PCV1,2,3, TTsuv and PPV1)

PCV1 was found in minipig # 1 (liver and spleen) and minipig # 2 (PBMCs, skin A and skin B), but also in minipig # 4 not showing clinical signs (blood). PCV3 was found in minipig # 1 (blood) and in minipig # 2 (skin B). PCV1 and PCV3, but no other viruses were found in

Table 4. Summary of the virus detections in seven Göttingen Minipigs with DPS and one animal not showing clinical signs using PCR methods. For details see Table 3 and S3 Table. The outstanding detection of PLHV-3 in animal # 5 is marked with a red circle.

Animal	PCMV/PRV	PCV1	PCV2	PCV3	PCV4	PLHV-3	PLHV-1,2,4
1	+	+	-	+	-	nt	-
2	+	+	-	+	-	nt	-
3	+	+	-	-	-	nt	-
4 (unaffected)	-	+	-	+	-	nt	-
5	-	-	-	-	-	+	-
6	-	-	-	-	nt	-	.*
7	-	-	-	-	nt	-	.*
8	-	-	-	-	nt	-	.*
9	nt	nt	nt	nt	nt	nt	nt

PCMV/PRV; porcine cytomegalovirus/porcine roseolovirus; PCV1, 2, 3, 4, porcine circovirus 1, 2, 3, 4; PLHV-1, -2, -3, porcine lymphotropic herpesvirus -1, -2, -3; nt, not tested, * PLHV-4 was not tested in these animals, PLHV1, 2 were negative; nt, not tested.

<https://doi.org/10.1371/journal.pone.0281521.t004>

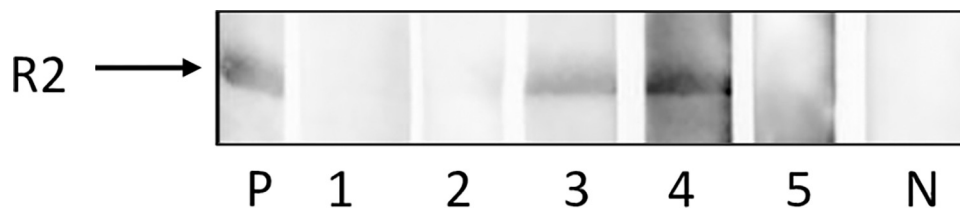

Fig 4. Western blot analysis of serum and plasma of pigs with and without DPS for antibodies against PCMV/PRV. Serum and plasma were tested at a dilution of 1:150 against the recombinant R2 fragment of the gB protein of PCMV/PRV, P, positive control serum; 1, serum # 5; 2, plasma # 5; 3, plasma # 3; 4, serum # 1; 5, serum # 4 (without clinical signs), N, negative control serum. Exposure time 1 sec.

<https://doi.org/10.1371/journal.pone.0281521.g004>

GöMPs # 1 and # 48, which were housed closely together. In conclusion, minipig # 1 was infected with three viruses (PCMV/PRV, PCV1 and PCV3) and minipigs # 2 and # 3 with two viruses (PCMV/PRV and PCV1 or PCV1 and PCV3). In all other animals none of these three viruses were detected. The viruses PCV2, PCV4, PPV1, TTSuV1, TTSuV2 and HEV were not found in any of the tested animals. In previous studies analyzing GöMP PCV2 was found in five of 31 animals [27, 29] and HEV in nine of 40 animals [24] (Table 5). SARS-CoV-2 was not found in the pigs. All these viruses were also not found in pig # 5 (Table 3).

Occurrence of PERV-C

It is well known, that PERV-A and PERV-B are present in the genomes of all pigs, whereas PERV-C is not necessarily present in all pigs. Therefore, all animals with DPS and the animal with no clinical signs were screened for PERV-C. All animals had integrated PERV-C (as well as PERV-A and PERV-B) in their genome (Table 3, S4 Table).

Enhanced expression of PERV

When the expression of PERV was investigated using a real-time RT-PCR, expression in minipig # 1 was detected in the liver and spleen, no expression was detected in the affected and unaffected skin (Fig 5A). In minipig # 3 expression was detected mainly in unstimulated and

Table 5. Summary of the screening of control Göttingen Minipigs from Ellegaard Göttingen Minipigs A/S and from the University Göttingen using PCR-based and Western blot analysis. The references are indicated in brackets.

Virus	GöMP from Ellegard Göttingen Minipigs A/S	GöMP from the Göttingen University [27]
	PCR method*	PCR method*
HEV	9/40 [24]	0/10
PCMV/PRV	12/39 [25, 41]	0/10
PLHV-1	1/20 [25, 41, 74]	2/11
PLHV-2	0/10 [74]	2/11
PLHV-3	0/20 [25, 74]	2/11
PCV1	0/21 [60]	nt
PCV2	0/21 [60]	2/10
PCV3	0/10 [unpublished]	0/10
PERV-C	26/26 [47]	10/10

HEV, hepatitis E virus; PCMV/PRV; porcine cytomegalovirus/porcine roseolovirus; PLHV-1, -2, -3, porcine lymphotropic herpesvirus -1, -2, -3; PCV1, 2, 3, porcine circovirus 1, 2, 3; PERV, porcine endogenous retrovirus;

*positive animals/total animals using nested and/or real-time PCR; nt, not tested.

<https://doi.org/10.1371/journal.pone.0281521.t005>

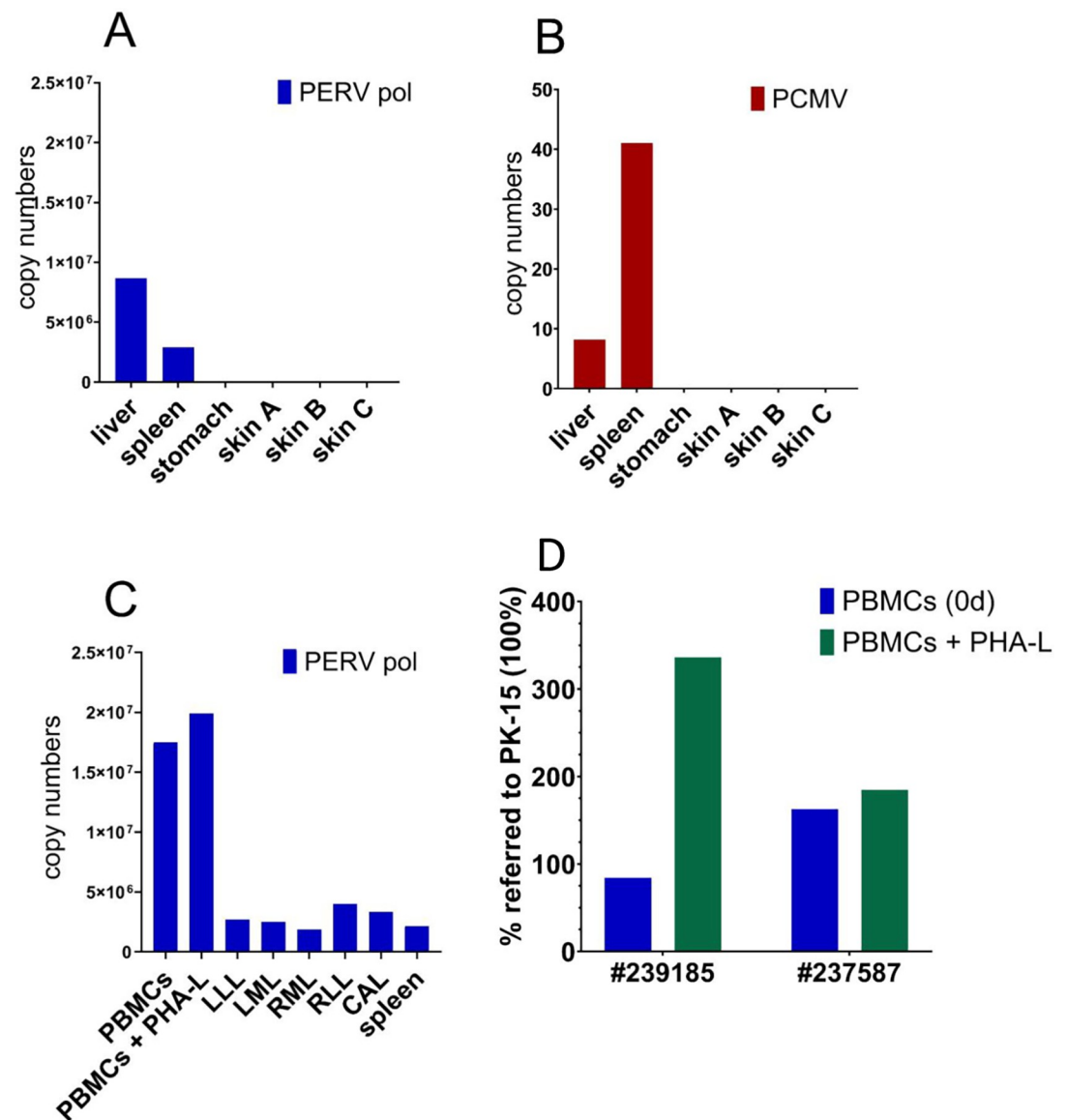

Fig 5. Gene expression of PERV and PCMV in different organs of pigs with DPS. Gene expression is displayed for two minipigs: minipig # 1 (A and B) and minipig # 2 (C). Skin A, B, C refer to the skin regions indicated in Fig 1. PHA-L, lymphocyte-specific phytohemagglutinin. The liver lobes are indicated as: LLL, left lateral lobe; LML, left medium lobe; RML, right medium lobe; RLL, right lateral lobe; CAL, caudate lobe. PERVpol indicated primer pairs used to detect the highly conserved polymerase gene of PERV. D, Increase of PERV expression after mitogen stimulation. PBMCs from pig # 2 and pig # 3 were incubated with the mitogen lymphocyte-specific phytohemagglutinin (PHA-L). Gene expression of PERVpol was referred to the expression in PK-15 cells which was set 100%.

<https://doi.org/10.1371/journal.pone.0281521.g005>

stimulated PBMCs and to a lower extent in liver lobes and spleen detected in the liver (Fig 5C). It is important to underline that PERV expression is enhanced in PBMCs from pigs # 2 stimulated by the T cell mitogen phytohemagglutinin (PHA) compared with unstimulated PBMCs (Fig 5D).

Detection of PERV-A/C

PERV-A/C recombinants are the product of a recombination between PERV-A and PERV-C, the recombinants can be found in somatic cells, but never in the germ line of pigs. Since in all analyzed minipigs PERV-C was found integrated in their genome, the probability of recombination with PERV-A exists. Among the minipigs with DPS, PERV-A/C was found only in one animal, pig # 6 (S3 Table). PERV-A/C was found in the liver, spleen, in the affected and also in the unaffected skin of this animal. PERV-A/C was also found in freshly isolated PBMCs and in PBMCs 5 days after incubation with and without PHA-L. In the cultured PBMCs the expression of PERV-A/C was 13 times higher compared with the uncultured, in the PHA-stimulated PBMCs 42 times higher compared with the expression in unstimulated PBMCs.

Expression of PCMV/PRV

PCMV/PRV was detected in the liver, spleen and all skin samples (skins A, B and C) of minipig # 1. Whereas PCMV/PRV specific mRNA was found in liver and spleen, the expression of PCMV/PRV was lower in the skin samples (Fig 5B). When serum from animal # 1 was screened for antibodies against PCMV/PRV performing a Western blot analysis using a recombinant C-terminal fragment of the gB protein of PVMV/PRV, virus-specific antibodies were detected, indicating the expression of virus protein and antibody production (Fig 4). In contrast, sera or plasma from animals # 5 and # 4 were negative in the Western blot analysis (Fig 4). Animals # 5 and # 4 (the animal without clinical signs) were negative in the PCR assay (Tables 3, 4) Serum from animal # 3 was positive for antibodies against PCMV/PRV and in the PCR assay (S3 Table, Fig 4).

Comparison with previously analyzed GöMP

In the past we studied a large number of GöMP both in the Ellegaard Göttingen Minipigs A/S facility [24–26, 29, 32, 56] as well as in the Göttingen University where the animals were originally generated [27]. In none of the animals clinical signs of DPS had been observed. Nevertheless, some of the animals were carrier of PCMV/PRV, PLHV-1 to -3, and PCV2 (Table 5). Using real-time PCR, 12/39 animals (30%) were PCMV/PRV-positive in the first facility, none of ten animals in the second facility. PLHV-3 was found in two of 11 animals from the Göttingen University [32] (Table 5). All animals with DPS carried in their genome PERV-C (Table 3, S4 Table) and this is in concordance with previous investigations showing that all GöMPs carry PERV-C in their genome [27, 28] (Table 5). In these previous studies analyzing GöMP, PCV2 was found in five of 31 animals [27, 29] and HEV in nine of 40 animals [24] (Table 5).

Results of the next generation sequencing

A differential gene expression was observed when skin punches from affected (skin A) and unaffected skin (skin C) from pig #237587 were analyzed for gene expression on an Illumina platform, (Table 6, S5, S6 Tables). Significant differences were observed when the bacteria were analyzed (Table 6). Concerning the viruses, an elevated expression of retroviruses was observed (0.20169% in the affected skin versus 0.14270% in the unaffected skin). PERVs and members of the family *Astroviridae* were the only porcine viruses found by this method, whereas the astroviruses were found expressed only in the unaffected skin. Viruses of the families *Bromoviridae* (single stranded DNA viruses), *Tombusviridae* (single-stranded positive sense RNA plant viruses), *Partitiviridae* (double stranded RNA viruses), and *Totiviridae* (also double stranded RNA viruses), which are all three increased in the affected skin, are viruses

Table 6. Comparative analysis of the abundance (in %) of taxonomic families obtained by a NGS approach for two skin areas from animal # 2. Skin A = affected region, skin B = not affected region.

family name	skin A	skin B
viruses		
Astroviridae	-	0.00126
Bromoviridae	0.00078	0.00413
Partitiviridae	0.00260	-
Retroviridae	0.20169	0.14270
Tombusviridae	-	0.00216
Totiviridae	0.23664	-
bacteria		
Aerococcaceae	1.32415	0.10115
Bacillaceae	2.22009	1.50864
Bifidobacteriaceae	-	0.02579
Bradyrhizobiaceae	-	0.03039
Carnobacteriaceae	10.59616	3.34821
Caulobacteraceae	0.02112	0.02721
Chitinophagaceae	-	0.01575
Chromatiaceae	1.00861	1.59915
Clostridiaceae	0.09402	0.21558
Comamonadaceae	0.35762	0.75179
Corynebacteriaceae	0.43344	0.57392
Cytophagaceae	0.03730	0.04311
Enterobacteriaceae	1.49426	0.19609
Erwiniaceae	0.19052	3.52957
Flavobacteriaceae	0.57518	2.72180
Hymenobacteraceae	-	0.02017
Lachnospiraceae	0.10342	0.22600
Lactobacillaceae	0.29614	0.66481
Microbacteriaceae	0.82117	0.89084
Micrococcaceae	0.29237	0.27627
Moraxellaceae	3.50792	0.26554
Nocardiaceae	0.03838	0.13326
Nocardioidaceae	-	0.04069
Oscillospiraceae	0.09767	0.18152
Oxalobacteraceae	0.70133	0.02254
Paenibacillaceae	3.31762	-
Peptostreptococcaceae	0.09820	0.39591
Prevotellaceae	-	0.01672
Pseudomonadaceae	0.02996	0.10034
Rhizobiaceae	-	0.02203
Rhodobacteraceae	0.10724	0.08106
Rikenellaceae	-	0.01589
Shewanellaceae	-	0.06205
Sphingobacteriaceae	1.99492	0.27949
Sphingomonadaceae	-	0.11843
Staphylococcaceae	0.11964	0.22569
Streptococcaceae	1.08385	6.83383
Turicibacteraceae	-	0.04730

(Continued)

Table 6. (Continued)

family name	skin A	skin B
Vibrionaceae	0.03100	-
Weeksellaceae	1.37526	10.94751
Xanthomonadaceae	0.30021	0.19986
others		
Aspergillaceae	0.55678	-
Debaryomycetaceae	0.90582	1.04257
Lichtheimiaceae	1.97649	1.43582
Phycomycetaceae	-	16.85101
Rhizopodaceae	5.33430	3.94577
Saccharomycetaceae	0.75351	0.40067
Trichosporonaceae	-	0.05918

- = not detected; in bold = abundance of more than 1.0%

<https://doi.org/10.1371/journal.pone.0281521.t006>

infecting plants, fungi and parasites. They obviously are associated with the hay or straw in the animal stables.

Discussion

This is the first comprehensive analysis of GöMP with DPS, searching for a virus which may be the cause or at least involved in the pathogenesis of DPS. Since the DPS has similarities with erythema multiforme in pigs and humans and since the human erythema multiforme is associated with a herpesvirus, HSV, a herpes virus was suggested to be involved in the pathogenesis of DPS. In addition, the pig syndrome is short in duration, comparable to herpes labialis lip injury in humans. The investigations are also of great interest, because the similarity between the skin of humans and pigs makes the pig an ideal model for use in nonclinical dermal studies [57]. Features of swine skin that are similar to that of humans include a firm attachment to underlying structures, relatively thick epidermis, dermal to epidermal thickness ratios, similar dermal collagen and elastin content, and variance in cutaneous pigment [58].

For the virological studies it is of great importance, that in the best analyzed GöMP, minipig # 5, only one virus was detected in the animal, PLHV-3 (Table 3). PLHV-3 could not be analyzed in the pigs # 1, and # 2, due to restricted sample material for testing. PCMV/PRV was found in GöMPs # 1, # 2, and # 3 (Table 4, S3 Table), but not in minipig # 5, neither by PCR nor by antibody testing. PCMV/PRV was detected in different lobes of the liver of animal # 3. Although the differences in the ct values are not significant (left lateral lobe ct 38.28, left middle lobe ct 36.33, right middle lobe ct 35.58, right lateral lobe ct 37.42), the differences in the ct values indicate differences in virus replication in different liver regions. Significant differences in the virus load were observed when different lobes of a liver were screened for PERV copies [59]. This was remarkable because PERVs despite that they were endogenous viruses they were shown to be highly active in living pigs [60]. A nonhomogenous distribution of the human immunodeficiency virus was observed in the spleen of infected humans [61]. These data indicate that most viruses are distributed nonequally in organs of infected individuals. This was also observed when PLHV-3 was analyzed in different lobes of animal # 5 (Table 3).

Most interestingly, GöMPs # 1, # 2, and # 3 with DPS were positive for PCV1, but the GöMPs without clinical signs, # 4, was PCV1-positive, too. Minipig # 4 was housed at Scantox and not in the breeding colony of Ellegaard Göttingen Minipigs A/S. The detection of PCV1

in GöMPs is something new. When GöMPs from the Ellegaard Göttingen Minipigs A/S facility were screened the first time, the animals were not tested for PCV1 [24, 25]. When they were tested for PCV1 the first time, none of the 21 screened animals were positive [29]. The minipigs with DPS # 6, # 7, # 8, tested still at RKI, were also PCV1-negative (S3 Table). However, the testing was based on a conventional PCR which is less sensitive compared with the more sensitive real-time PCR. The real-time PCR was used for testing the minipigs # 1, # 2, # 3 and # 4, at the Institute of Virology. PCV1 was thought to be apathogenic in pigs (for review see [62, 63]). Since the minipig not showing any clinical signs was also PCV1-positive, this virus could contribute to the DPS only when another factor is involved. Such a co-factor may be stress, bacterial infection or infection with another virus.

Screening for viral infections was complicated by difficulties in isolating DNA and RNA from pig skin, especially from the affected skin. The skin structure of mammals is mainly composed of three distinct layers: subcutis, dermis, and epidermis. Pig skin has a similar epidermis as human skin, with a comparable thickness. Both human and porcine dermis is divided into a papillary layer (pars papillaris) and a reticular layer (pars reticularis). Porcine dermal collagen is similar to human dermal collagen biochemically. The subcutis is the fatty subdermal layer of the skin. In humans and pigs, this fat layer is the main insulation component [64]. Therefore, several histological and immuno-histochemical similarities exist between porcine and human skin [65]. With a few exceptions, there are no publications describing how to isolate nucleic acids from pig skin [30, 66]. Based on these publications we included an incubation step of the skin with collagenase and hyaluronidase (see [Materials and methods](#)).

PERV-C, which is in contrast to PERV-A and PERV-B not present in the genome of all pigs, was found integrated in all studied here GöMP (Table 3, S4 Table). This is in concordance with previous investigations showing that all GöMPs carry PERV-C in their genome [27, 28] (Table 5). PERV expression was found enhanced in PBMCs from pigs # 2 stimulated by the T cell mitogen phytohemagglutinin (PHA) compared with unstimulated PBMCs (Fig 5D). This confirmed previous results in GöMPs [27, 28] and other pig breeds [67] that treatment with a mitogen, here PHA, increases PERV expression.

It is of great interest, that PERV-A/C was found in one of the DPS pigs, pig # 6. The virus was found in different organs of the pig, including the affected and unaffected skin. PERV-A/C was highly expressed in the PBMCs after incubation with and without PHA-L. This is also new since in previous investigations PERV-A/C was never found in GöMPs from the Ellegaard Göttingen Minipigs A/S facility [28]. PERV-A/C was however found in two cases of GöMPs from the facility of the Göttingen University, where the animals were developed in the past [27, 32]. In one case the newly isolated recombinant PERV-A/C was able to infect human cells [27, 32]. Whether the recombination and the wide distribution of PERV-A/C in minipig # 6 is associated with the DPS features remains unclear. PERV-A/C are of interest because they were characterized by higher replication titers compared with the paternal PERV-A [68, 69].

SARS-CoV-2 was not found in the pigs (S3 Table). This is in concordance with extensive studies showing that pigs cannot be infected with this virus [70–73].

Performing next generation sequencing (NGS), additional information on putative virus sequences and their expression in the affected skin region in comparison with the unaffected skin were expected. However, the results showed neither new porcine viral sequences, nor a difference between affected and unaffected skin regions concerning pig viruses, with exception of PERVs. Their expression was higher in the affected skin. As known from different analyses of the pig virome, viruses with known or suspected zoonotic potential were often not detected by NGS, but were revealed by more sensitive PCR-based methods (for review see [74]). Our data confirm these findings: Viruses detected in the skin of minipig # 3 by PCR, PCMV/PRV and PCV1 (Fig 2, Table 4) were not detected by NGS, with exception of the retroviruses

(Table 3). Therefore, this method did not contribute to the solution of the problem, which virus, if any, may be involved in the pathogenesis of DPS.

Only PLHV-3, but no other viruses, was found in one animal, minipig # 5. It was found in the affected skin, but also in the unaffected skin and other organs of the pig (Table 3). It is important to note that PLHV-3 was also found in four of five Greek pigs suffering from erythema multiforme [16]. Unfortunately, animals # 1, # 2, and # 4 were not tested for PLHV-3 due to the absence of sufficient material. PLHV-3 was not found in previous studies in GöMP from the Ellegaard Göttingen Minipigs A/S facility [25], but 2 out of 11 animals from the Göttingen university facility were positive [27] (Table 6).

PLHV-3, also known as suid herpesvirus 5 (SuHV-5), is a gammaherpesvirus assigned to the genus *Macavirus* [75]. The role of PLHV-3 as primary pathogen of swine, or as co-factors in other viral infections, is largely unknown. PLHV-3 was frequently found in the blood and in lymphoid organs of domestic and feral pigs from different geographic locations. PLHV-3 was detected predominantly in B-cells [44]. 48% of German pigs and 65% of Italian pigs were found PLHV-3 positive [44]. The occurrence of PLHV-3 varies between 5 and 65% in various studies performed in Germany, Italy, Spain, France, USA, and Ireland [44, 49, 76, 77]. PLHV-3 was also detected in wild boars [78]. A latent as well as productive PLHV-3 infection was found in the porcine B-cell line L23 [44, 79]. Since PLHV-3 is a herpesvirus capable of latency, a Western blot assay was developed based on a recombinant fragment of the gB protein of PLHV-1, which also should detect antibodies against PLHV-3 [56]. Using this newly developed Western blot analysis, PLHV was detected in slaughterhouse pigs [56], and in Aachen minipigs [33], but not in GöMPs [56]. Using a PCR method, PLHV-3 was found in 0/10 GöMPs, 2/8 Aachen minipigs, 0/10 Mini LEWE minipigs [35] and 10/36 slaughterhouse pigs [56]. The fact that PLHV-3 was not found previously in GöMPs using PCR [25, 27, 56] is interesting considering that PLHV-3 was detected in the affected skin, the unaffected skin and other organs of the GöMP #349753 suffering from DPS (Table 3). The fact that all viruses found in DPS pigs were also found in animals without clinical signs of disease, suggests a multifactorial cause of DPS.

Of interest is also the fact that the expression of PERVs is slightly higher in the affected skin compared with the unaffected skin (Table 6). This may be due to inflammation and infiltration of activated immune cells. The expression of PERVs is much higher in PBMCs after stimulation by the mitogen PHA, simulating the activation of immune cells in an immune response as shown by RT-PCR (Fig 5D).

Further investigations on minipigs suffering from DPS should be performed. First of all, more tissue samples are needed, especially from the affected and neighboring skin. However, samples from other tissues are also required for comparative analyses. This will allow screening for all viruses and performing repeated testing.

To summarize, different viruses were detected in the affected animals and in the affected skin, with one individual being of great interest due to having only PLHV-3. However, all viruses have also been found in unaffected animals. Consequently, we suggest that DPS has a multifactorial cause. However, elimination of the detected viruses from GöMPs using early weaning, vaccines, antiviral drugs, Caesarean delivery, colostrum deprivation, and embryo transfer may prevent DPS.

Supporting information

S1 Table. Data on sex, age, housing and others concerning the studied GöMP with and without DPS.

(DOCX)

S2 Table. Clinical signs, macroscopic and histopathological/microscopic findings of the analyzed pigs.

(DOCX)

S3 Table. Overview of the PCR results of six Göttinger Minipigs with dippity pig syndrome (DPS).

(DOCX)

S4 Table. Detection of integrated PERVs in six Göttingen Minipigs with DPS and one unaffected animal.

(DOCX)

S5 Table. Abundance of microbiological taxa obtained by an NGS approach for skin A (affected skin region) from animal # 3. The selected taxa refer to the least common denominator of the data revealed by NGS approach independently of the taxon.

(DOCX)

S6 Table. Abundance of microbiological taxa obtained by an NGS approach for skin B (affected skin region) from minipig # 3. The selected taxa refer to the least common denominator of the data revealed by NGS approach independently of the taxon.

(DOCX)

S1 Fig. Lower back of GöMP # 6 with acute DPS, also showing an enlarged view, and GöMPs # 7 after healing.

(PPTX)

Acknowledgments

We wish to thank the caretakers, technicians, pathologists and veterinarians involved in the sampling and handling of tissue from the affected animals.

Author Contributions

Conceptualization: Kari Kaaber, Joachim Denner.

Data curation: Joachim Denner.

Formal analysis: Hina Jhelum, Nanna Grand, Sabrina Halecker, Michelle Salerno, Robert Prate, Luise Krüger, Yannick Kristiansen, Ludwig Krabben, Lars Möller, Michael Laue, Kari Kaaber.

Funding acquisition: Benedikt Kaufer, Joachim Denner.

Investigation: Hina Jhelum, Nanna Grand, Sabrina Halecker, Robert Prate, Luise Krüger, Yannick Kristiansen, Ludwig Krabben, Lars Möller, Michael Laue.

Methodology: Sabrina Halecker.

Project administration: Joachim Denner.

Resources: Nanna Grand, Kirsten Rosenmay Jacobsen, Michelle Salerno, Kari Kaaber, Joachim Denner.

Supervision: Benedikt Kaufer, Joachim Denner.

Validation: Joachim Denner.

Writing – original draft: Kari Kaaber, Joachim Denner.

Writing – review & editing: Hina Jhelum, Nanna Grand, Kirsten Rosenmay Jacobsen, Sabrina Halecker, Michelle Salerno, Robert Prate, Luise Krüger, Yannick Kristiansen, Ludwig Krabben, Lars Möller, Michael Laue, Benedikt Kaufer, Kari Kaaber, Joachim Denner.

References

1. Tynes V: Common dermatologic conditions in Vietnamese potbellied pigs—Part I: dry skin, mange, and dippity pig syndrome, *Exotic Pet Pract* 1996;1:1–2.
2. Dijkhorst M, Stolte S, Meijer F: What is known about the dippity pig syndrome? *Tijdschr Diergeneesk* 2018; 143:28.
3. McInnes EF, McKeag S: A brief review of infrequent spontaneous findings, peculiar anatomical microscopic features, and potential artifacts in Göttingen minipigs. *Toxicol Pathol* 2016; 44:338–345.
4. Helke K, Nelson K, Sargeant A. Chapter 20—Animal Models in Toxicologic Research: Pig. In: Haschek WM, Rousseaux CG, Wallig MA, Bolon B (eds.) *Haschek and Rousseaux's Handbook of Toxicologic Pathology* (Fourth Edition). Volume 1: Principles and Practice of Toxicologic Pathology. Academic Press, 2022, pp 751–776.
5. Carr W, Wilbers A. Pet pig medicine 2. The sick pig. In *Practice* 2008; 30:214–22.
6. Amalraj A, Matthijs A, Schoos A, Neirynck W, De Coensel E, Bernaerdt E, et al. Health and management of hobby pigs: a review. *Vlaams Diergeneeskundig Tijdschrift*, 2018; 87.
7. <https://petpigs.com/education/disease-and-conditions/dippity-pig-syndrome/> (North American Pet Pig Association) (assessed on March, 2nd, 2022).
8. <https://www.isvma.org/wp-content/uploads/2018/10/Pig-ISVMA.pdf> (Illinois State Veterinary Medical Association) (assessed on March, 2nd, 2022).
9. <https://www.pigadvocates.com/dippity-pig-syndrome.html> (Pig Advocates League) (assessed on March, 2nd, 2022).
10. <https://springhillequine.com/dippity-pig/> (Springhill Equine Veterinary Clinic) (assessed on March, 2nd, 2022).
11. Grünwald P, Mockenhaupt M, Panzer R, Emmert S. Erythema multiforme, Stevens-Johnson syndrome/toxic epidermal necrolysis—diagnosis and treatment. *J Dtsch Dermatol Ges.* 2020; 18(6):547–553. <https://doi.org/10.1111/ddg.14118> PMID: 32469468
12. Zhu Q, Wang D, Peng D, Xuan X, Zhang G. Erythema multiforme caused by varicella-zoster virus: A case report. *SAGE Open Med Case Rep.* 2022; 10:2050313X221127657. <https://doi.org/10.1177/2050313X221127657> PMID: 36189457
13. Heinze A, Tollefson M, Holland KE, Chiu YE. Characteristics of pediatric recurrent erythema multiforme. *Pediatr Dermatol.* 2018; 35(1):97–10. <https://doi.org/10.1111/pde.13357> PMID: 29231254
14. Newkirk RE, Fomin DA, Braden MM. Erythema Multiforme Versus Stevens-Johnson Syndrome/Toxic Epidermal Necrolysis: Subtle Difference in Presentation, Major Difference in Management. *Mil Med.* 2020; 185(9–10):e1847–e1850. <https://doi.org/10.1093/milmed/usaa029> PMID: 32373930
15. Papatsiros VG, Athanasiou LV, Psalla D, Petridou E, Maragkakis GG, Papatsas I, et al. Erythema Multiforme Associated with Respiratory Disease in a Commercial Breeding Pig Herd. *Viral Immunol.* 2015; 28(8):464–71. <https://doi.org/10.1089/vim.2015.0063> PMID: 26266696
16. Halecker S.; Papatsiros V.; Psalla D.; Krabben L.; Kaufer B.; Denner J. Virological Characterization of Pigs with Erythema Multiforme. *Microorganisms* 2022; 10:652. <https://doi.org/10.3390/microorganisms10030652> PMID: 35336226
17. Grand N. Diseases of minipigs. In *The Minipig in Biomedical Research*. McNulty PA, Dayan AD, Ganderup NC, Hastings KL, Eds. Boca Raton, FL: CRC Press Taylor & Francis Group, 2012.
18. Cameron R. Diseases of the skin. In *Diseases of Swine*, 9th ed.; Straw B, Zimmerman JJ, D'Allaire S, Taylor DJ, Eds. Blackwell, Oxford, UK, 2006; pp. 1131–1143.
19. Straw BE, Dewey CE, and Wilson MR. Differential diagnosis of disease. In *Diseases of Swine*. 9th ed.; Straw B, Zimmerman JJ, D'Allaire S, Taylor DJ, Eds. Blackwell, Oxford, UK 2006; pp. 241–286.
20. Thibault S, Drolet R, Germain MC, et al. Cutaneous and systemic necrotizing vasculitis in swine. *Vet Pathol* 1998; 35:108–116. <https://doi.org/10.1177/030098589803500204> PMID: 9539364
21. Bollen P, Ellegaard L. The Göttingen Minipig in Pharmacology and Toxicology. *Pharmacology & Toxicology.* 1997;80 Suppl 2(2):3–4.
22. <https://minipigs.dk/goettingen-minipigs> (accessed on July, 8th, 2021).

23. Morozov VA, Ludwig S, Ludwig B, Rotem A, Barkai U, Bornstein SR, et al. Islet cell transplantation from Gottingen minipigs to cynomolgus monkeys: analysis of virus safety. *Xenotransplantation*. 2016; 23(4):320–327.
24. Morozov VA, Morozov AV, Rotem A, Barkai U, Bornstein S, Denner J. Extended Microbiological Characterization of Gottingen Minipigs in the Context of Xenotransplantation: Detection and Vertical Transmission of Hepatitis E Virus. *PLoS One*. 2015; 10(10):e0139893.
25. Morozov VA, Plotzki E, Rotem A, Barkai U, Denner J. Extended microbiological characterization of Gottingen minipigs: porcine cytomegalovirus and other viruses. *Xenotransplantation*. 2016; 23(6):490–496.
26. Plotzki E, Keller M, Ivanusic D, Denner J. A new Western blot assay for the detection of porcine cytomegalovirus (PCMV). *J Immunol Methods*. 2016; 437:37–42. <https://doi.org/10.1016/j.jim.2016.08.001> PMID: 27498035
27. Krüger L, Kristiansen Y, Reuber E, Möller L, Laue M, Reimer C, et al. A Comprehensive Strategy for Screening for Xenotransplantation-Relevant Viruses in a Second Isolated Population of Göttingen Minipigs. *Viruses*. 2019; 12(1):38.
28. Semaan M, Rotem A, Barkai U, Bornstein S, Denner J. Screening pigs for xenotransplantation: prevalence and expression of porcine endogenous retroviruses in Göttingen minipigs. *Xenotransplantation*. 2013; 20(3):148–56.
29. Heinze J, Plotzki E, Denner J. Virus Safety of Xenotransplantation: Prevalence of Porcine Circovirus 2 (PCV2) in Pigs. *Ann Virol Res*. 2016; 2(3): 1023.
30. Reimann E, Abram K, Köks S, Kingo K, Fazeli A. Identification of an optimal method for extracting RNA from human skin biopsy, using domestic pig as a model system. *Sci Rep*. 2019; 9(1):20111. <https://doi.org/10.1038/s41598-019-56579-5> PMID: 31882887
31. Denner J. Sensitive detection systems for infectious agents in xenotransplantation. *Xenotransplantation*. 2020; 18:e12594. <https://doi.org/10.1111/xen.12594> PMID: 32304138
32. Halecker S, Krabben L, Kristiansen Y, Krüger L, Möller L, Becher D, et al. Rare isolation of human-tropic recombinant porcine endogenous retroviruses PERV-A/C from Göttingen minipigs. *Virol J*. 2022; 19(1):30.
33. Plotzki E, Heinrichs G, Kubícková B, Ulrich RG, Denner J. Microbiological characterization of a newly established pig breed, Aachen Minipigs. *Xenotransplantation*. 2016 Mar; 23(2):159–67. <https://doi.org/10.1111/xen.12233> PMID: 26991265
34. Morozov VA, Heinrichs G, Denner J. Effective Detection of Porcine Cytomegalovirus Using Non-Invasively Taken Samples from Piglets. *Viruses*. 2017; 9(1):9. <https://doi.org/10.3390/v9010009> PMID: 28085106
35. Halecker S, Metzger J, Strube C, Krabben L, Kaufer B, Denner J. Virological and Parasitological Characterization of Mini-LEWE Minipigs Using Improved Screening Methods and an Overview of Data on Various Minipig Breeds. *Microorganisms*. 2021; 9(12):2617. <https://doi.org/10.3390/microorganisms9122617> PMID: 34946218
36. Xenotransplantation Denner J. and Hepatitis E virus. *Xenotransplantation*. 2015; 22(3):167–73.
37. Denner J, Längin M, Reichart B, Krüger L, Fiebig U, Mokele M, et al. Impact of porcine cytomegalovirus on long-term orthotopic cardiac xenotransplant survival. *Sci Rep*. 2020; 10(1):17531. <https://doi.org/10.1038/s41598-020-73150-9> PMID: 33067513
38. Denner J. Reduction of the survival time of pig xenotransplants by porcine cytomegalovirus. *Virol J*. 2018; 15(1):171. <https://doi.org/10.1186/s12985-018-1088-2> PMID: 30409210
39. Denner J. Xenotransplantation and porcine cytomegalovirus. *Xenotransplantation*. 2015; 22(5):329–35. <https://doi.org/10.1111/xen.12180> PMID: 26381491
40. Griffith BP, Goerlich CE, Singh AK, Rothblatt M, Lau CL, Shah A, et al. Genetically Modified Porcine-to-Human Cardiac Xenotransplantation. *N Engl J Med*. 2022; 387(1):35–44. <https://doi.org/10.1056/NEJMoa2201422> PMID: 35731912
41. Denner J. The porcine cytomegalovirus (PCMV) will not stop xenotransplantation. *Xenotransplantation*. 2022; 29(3):e12763. <https://doi.org/10.1111/xen.12763> PMID: 35695336
42. Jothikumar N.; Cromeans T.L.; Robertson B.H.; Meng X.J.; Hill V.R. A broadly reactive one-step real-time RT-PCR assay for rapid and sensitive detection of hepatitis E virus. *J. Virol. Methods* 2006; 131:65–71. <https://doi.org/10.1016/j.jviromet.2005.07.004> PMID: 16125257
43. Mueller N.J.; Barth R.; Yamamoto S.; Kitamura H.; Patience C.; Yamada K, et al. Activation of Cytomegalovirus in Pig-to-Primate Organ Xenotransplantation. *J. Virol*. 2002; 76:4866–4872.
44. Chmielewicz B.; Goltz M.; Franz T.; Bauer C.; Brema S.; Ellerbrok H.; et al. A novel porcine gammaherpesvirus. *Virology* 2003; 308,317–329. [https://doi.org/10.1016/s0042-6822\(03\)00006-0](https://doi.org/10.1016/s0042-6822(03)00006-0) PMID: 12706081

45. Chen N.; Xiao Y.; Li X.; Li S.; Xie N.; Yan X.; et al. Development and application of a quadruplex real-time PCR assay for differential detection of porcine circoviruses (PCV1 to PCV4) in Jiangsu province of China from 2016 to 2020. *Transbound. Emerg. Dis.* 2021; 68:1615–1624. <https://doi.org/10.1111/tbed.13833> PMID: 32931644
46. Palinski R.; Piñeyro P.; Shang P.; Yuan F.; Guo R.; Fang Y.; et al. A Novel Porcine Circovirus Distantly Related to Known Circoviruses Is Associated with Porcine Dermatitis and Nephropathy Syndrome and Reproductive Failure. *J. Virol.* 2017, 91, e01879. <https://doi.org/10.1128/JVI.01879-16> PMID: 27795441
47. Opriessnig T.; Shen H.G.; Pal N.; Ramamoorthy S.; Huang Y.W.; Lager K.M.; et al. A Live-Attenuated Chimeric Porcine Circovirus Type 2 (PCV2) Vaccine Is Transmitted to Contact Pigs but Is Not Upregulated by Concurrent Infection with Porcine Parvovirus (PPV) and Porcine Reproductive and Respiratory Syndrome Virus (PRRSV) and Is Efficacious in a PCV2b-PRRSV-PPV Challenge Model. *Clin. Vaccine Immunol.* 2011, 18, 1261–1268. <https://doi.org/10.1128/CVI.05057-11> PMID: 21653745
48. Xiao CT, Giménez-Lirola L, Huang YW, Meng XJ, Halbur PG, Opriessnig T. The prevalence of Torque teno sus virus (TTSuV) is common and increases with the age of growing pigs in the United States. *J Virol Methods.* 2012; 183(1):40–4. <https://doi.org/10.1016/j.jviromet.2012.03.026> PMID: 22484614
49. McMahon K.J.; Minihan D.; Campion E.M.; Loughran S.T.; Allan G.; McNeilly F.; et al. Infection of pigs in Ireland with lymphotropic gamma-herpesviruses and relationship to postweaning multisystemic wasting syndrome. *Vet. Microbiol.* 2006, 116, 60–6. <https://doi.org/10.1016/j.vetmic.2006.03.022> PMID: 16672182
50. Takeuchi Y.; Patience C.; Magre S.; Weiss R.A.; Banerjee P.T.; Le Tissier P. et al. Host range and interference studies of three classes of pig endogenous retrovirus. *J. Virol.* 1998, 72, 9986–9991. <https://doi.org/10.1128/JVI.72.12.9986-9991.1998> PMID: 9811736
51. Wood J.C.; Quinn G.; Suling K.M.; Oldmixon B.A.; Van Tine B.A.; Cina R. et al. Identification of Exogenous Forms of Human-Tropic Porcine Endogenous Retrovirus in Miniature Swine. *J. Virol.* 2004, 78, 2494–2501. <https://doi.org/10.1128/jvi.78.5.2494-2501.2004> PMID: 14963150
52. Yang L.; Guell M.; Niu D.; George H.; Lesha E.; Grishin D. et al. Genome-wide inactivation of porcine endogenous retroviruses (PERVs). *Science* 2015, 350, 1101–1104. <https://doi.org/10.1126/science.aad1191> PMID: 26456528
53. Hansen S., Franzo G., Menandro ML., Krabben L., Marino S.F., Kaufer B., et al. Prevalence of the porcine cytomegalovirus virus (PCMV), a porcine roseolovirus, in wild boars in Italy and Germany. *Arch. Virol.* 2023; 168:55.
54. Halecker S., Hansen S., Krabben L., Ebner F., Kaufer B., Denner J. How, where and when to screen for porcine cytomegalovirus (PCMV) in donor pigs for xenotransplantation. *Sci. Rep.* 2022; 12:21545. <https://doi.org/10.1038/s41598-022-25624-1> PMID: 36513687
55. Laue M. Electron Microscopy of Viruses. In: Thomas Müller-Reichert, editor, *Methods in Cell Biology* (Volume 96). Academic Press, 2010, p. 1.
56. Plotzki E.; Keller M.; Ehlers B.; Denner J. Immunological methods for the detection of porcine lymphotropic herpesviruses (PLHV). *J. Virol. Methods* 2016, 233, 72–77. <https://doi.org/10.1016/j.jviromet.2016.02.017> PMID: 27036503
57. Willard-Mack C, Ramani T, Auletta C: Dermatotoxicology: safety evaluation of topical products in minipigs: study designs and practical considerations. *Toxicol Pathol* 2016, 44, 382–390. <https://doi.org/10.1177/0192623315622585> PMID: 26839328
58. Monteiro-Riviere NA, Stromberg MW: Ultrastructure of the integument of the domestic pig (*Sus scrofa*) from one through fourteen weeks of age. *Anat Histol Embryol* 1985, 14, 97–115. <https://doi.org/10.1111/j.1439-0264.1985.tb00270.x> PMID: 3161419
59. Krüger L, Stillfried M, Prinz C, Schröder V, Neubert LK, Denner J. Copy Number and Prevalence of Porcine Endogenous Retroviruses (PERVs) in German Wild Boars. *Viruses.* 2020, 12(4), 419. <https://doi.org/10.3390/v12040419> PMID: 32276520
60. Denner J. How Active Are Porcine Endogenous Retroviruses (PERVs)? *Viruses.* 2016, 8(8), 215. <https://doi.org/10.3390/v8080215> PMID: 27527207
61. Delassus S, Cheynier R, Wain-Hobson S. Nonhomogeneous distribution of human immunodeficiency virus type 1 proviruses in the spleen. *J Virol.* 1992, 66(9), 5642–5645. <https://doi.org/10.1128/JVI.66.9.5642-5645.1992> PMID: 1501296
62. Opriessnig T, Karuppannan AK, Castro AMMG, Xiao CT. Porcine circoviruses: current status, knowledge gaps and challenges. *Virus Res.* 2020; 286:198044. <https://doi.org/10.1016/j.virusres.2020.198044> PMID: 32502553
63. Denner J, Mankertz A. Porcine Circoviruses and Xenotransplantation. *Viruses.* 2017; 9(4):83. <https://doi.org/10.3390/v9040083> PMID: 28425928

64. Debeer S, Le Luduec JB, Kaiserlian D, Laurent P, Nicolas JF, Dubois B, et al. Comparative histology and immunohistochemistry of porcine versus human skin. *Eur J Dermatol* 2013; 23(4): 456–66 <https://doi.org/10.1684/ejd.2013.2060> PMID: 24047577
65. Histological and functional comparisons of four anatomical regions of porcine skin with human abdominal skin. *Anat Histol Embryol*. 2019; 48(3):207–217.
66. Biase FH, Franco MM, Goulart LR, Antune RC. Protocol for extraction of genomic DNA from swine solid tissues. *Genetics and Molecular Biology*, 2002; 25, 3, 313–315.
67. Tacke SJ, Specke V, Denner J. Differences in release and determination of subtype of porcine endogenous retroviruses produced by stimulated normal pig blood cells. *Intervirology*. 2003; 46(1):17–24. <https://doi.org/10.1159/000068120> PMID: 12566695
68. Denner J, Specke V, Thiesen U, Karlas A, Kurth R. Genetic alterations of the long terminal repeat of an ecotropic porcine endogenous retrovirus during passage in human cells. *Virology*. 2003; 314(1):125–33. [https://doi.org/10.1016/s0042-6822\(03\)00428-8](https://doi.org/10.1016/s0042-6822(03)00428-8) PMID: 14517066
69. Harrison I, Takeuchi Y, Bartosch B, Stoye JP. Determinants of high titer in recombinant porcine endogenous retroviruses. *J Virol*. 2004; 78(24):13871–9. <https://doi.org/10.1128/JVI.78.24.13871-13879.2004> PMID: 15564495
70. Islam A, Ferdous J, Islam S, Sayeed MA, Rahman MK, Saha O, et al. Transmission dynamics and susceptibility patterns of SARS-CoV-2 in domestic, farmed and wild animals: Sustainable One Health surveillance for conservation and public health to prevent future epidemics and pandemics. *Transbound Emerg Dis*. 2021;25: <https://doi.org/10.1111/tbed.14356> PMID: 34694705
71. Buckley A, Falkenberg S, Martins M, Laverack M, Palmer MV, Lager K, et al. Intravenous, Intratracheal, and Intranasal Inoculation of Swine with SARS-CoV-2. *Viruses*. 2021; 13(8):1506. <https://doi.org/10.3390/v13081506> PMID: 34452371
72. Michelitsch A, Wernike K, Ulrich L, Mettenleiter TC, Beer M. SARS-CoV-2 in animals: From potential hosts to animal models. *Adv Virus Res*. 2021; 110:59–102. <https://doi.org/10.1016/bs.aivir.2021.03.004> PMID: 34353482
73. Vergara-Alert J, Rodon J, Carrillo J, Te N, Izquierdo-Useros N, Rodríguez de la Concepción ML, et al. Pigs are not susceptible to SARS-CoV-2 infection but are a model for viral immunogenicity studies. *Transbound Emerg Dis*. 2021; 68(4):1721–1725. <https://doi.org/10.1111/tbed.13861> PMID: 33007154
74. Denner J. The porcine virome and xenotransplantation. *Virol J* 2017 Sep 6; 14(1):171. <https://doi.org/10.1186/s12985-017-0836-z> PMID: 28874166
75. Denner J. Porcine Lymphotropic Herpesviruses (PLHVs) and Xenotransplantation. *Viruses*. 2021; 13(6):1072. <https://doi.org/10.3390/v13061072> PMID: 34199939
76. Meng X.J. Emerging and re-emerging swine viruses. *Transbound. Emerg. Dis*. 2012, 59 (Suppl. S1), 85–102.
77. Franzo G.; Drigo M.; Legnardi M.; Grassi L.; Menandro M.L.; Pasotto D. et al. Porcine Gammaherpesviruses in Italian Commercial Swine Population: Frequent but Harmless. *Pathogens* 2021, 10, 47. <https://doi.org/10.3390/pathogens10010047> PMID: 33430430
78. Porto GS, Leme RA, Dall Agnol AM, Souza TCGD, Alfieri AA, Alfieri AF. Porcine lymphotropic herpesvirus (Gammaherpesvirinae) DNA in free-living wild boars (*Sus scrofa* Linnaeus, 1758) in Brazil. *J Vet Sci*. 2021; 22(6):e81. <https://doi.org/10.4142/jvs.2021.22.e81> PMID: 34854266
79. Krüger L, Böttger J, Huang CA, Denner J. Absence of porcine endogenous retrovirus (PERV) production from pig lymphoma cell lines. *Virus Res*. 2021; 295:198286. <https://doi.org/10.1016/j.virusres.2020.198286> PMID: 33418025
80. Dieckhoff B.; Kessler B.; Jobst D.; Kues W.; Petersen B.; Pfeifer A. et al. Distribution and expression of porcine endogenous retroviruses in multi-transgenic pigs generated for xenotransplantation. *Xenotransplantation* 2009, 16, 64–73. <https://doi.org/10.1111/j.1399-3089.2009.00515.x> PMID: 19392721
81. Duvigneau J.; Hartl R.; Groiss S.; Gemeiner M. Quantitative simultaneous multiplex real-time PCR for the detection of porcine cytokines. *J. Immunol. Methods* 2005, 306, 16–27. <https://doi.org/10.1016/j.jim.2005.06.021> PMID: 16223507
82. Groenke N. Molecular Mechanism of Virus Attenuation by Codon Pair Deoptimization. Ph.D. Thesis, Free University, Berlin, Germany, 2019.