



## The Neural Gut–Brain Axis of Pathological Protein Aggregation in Parkinson's Disease and Its Counterpart in Peroral Prion Infections

Michael Beekes D

Review

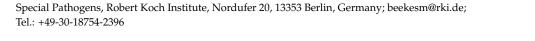

Prion and Prionoid Research Unit, ZBS 6-Proteomics and Spectroscopy, ZBS-Centre for Biological Threats and

Abstract: A neuropathological hallmark of Parkinson's disease (PD) is the cerebral deposition of abnormally aggregated  $\alpha$ -synuclein ( $\alpha$ Syn). PD-associated  $\alpha$ Syn ( $\alpha$ Syn<sup>PD</sup>) aggregates are assumed to act, in a prion-like manner, as proteinaceous nuclei ("seeds") capable of self-templated propagation. Braak and colleagues put forward the idea of a neural gut-brain axis mediating the centripetal spread of  $\alpha$ Syn<sup>PD</sup> pathology from the enteric nervous system (ENS) to the brain in PD. This has sparked great interest and initiated passionate discussions both in support of and opposing the suggested hypothesis. A precedent for the spread of protein seeds or seeding from the gastro-intestinal (GI) tract to the central nervous system (CNS) had been previously revealed for pathological prion protein in peroral prion infections. This article scrutinizes the similarities and dissimilarities between the pathophysiological spread of disease-associated protein aggregation along the neural gut-brain axis in PD is concluded to be not as robust as that established for peroral prion infections. New tools for the ultrasensitive detection of  $\alpha$ Syn<sup>PD</sup>-associated seeding activity in archived or fresh human tissue samples such as real-time quaking induced conversion (RT-QuIC) or protein misfolding cyclic amplification (PMCA) assays can possibly help to address this deficit in the future.

**Keywords:** Parkinson's disease; peroral prion infections; alpha-synuclein; prion protein; seeds; spread; enteric nervous system; vagus nerve

#### 1. Introduction

The deposition of misfolded and aggregated alpha-synuclein ( $\alpha$ Syn) in cerebral neuronal cell bodies or processes (referred to as Lewy bodies [LB] or Lewy neurites [LN], respectively [1]) and associated with synapses [2] is a neuropathological hallmark of idiopathic Parkinson's disease (abbreviated in the following simply as PD, since other forms of Parkinson's disease will not be addressed in this review). Pathological  $\alpha$ Syn species of PD ( $\alpha$ Syn<sup>PD</sup>) are assumed to act as proteinaceous nuclei ("seeds") which recruit endogenous cellular or post-translationally modified  $\alpha$ Syn and integrate it into their own misfolded oligomeric or polymeric aggregate structure. The seeding activity of  $\alpha$ Syn<sup>PD</sup> is thought to mediate, in a process of nucleation-dependent aggregation [3], self-templated propagation of the pathological protein state [4–6] (Figure 1).



Citation: Beekes, M. The Neural Gut–Brain Axis of Pathological Protein Aggregation in Parkinson's Disease and Its Counterpart in Peroral Prion Infections. *Viruses* 2021, 13, 1394. https://doi.org/10.3390/ v13071394

Academic Editors: Anthony E. Kincaid and Jason C. Bartz

Received: 15 June 2021 Accepted: 14 July 2021 Published: 18 July 2021

**Publisher's Note:** MDPI stays neutral with regard to jurisdictional claims in published maps and institutional affiliations.



**Copyright:** © 2021 by the author. Licensee MDPI, Basel, Switzerland. This article is an open access article distributed under the terms and conditions of the Creative Commons Attribution (CC BY) license (https:// creativecommons.org/licenses/by/ 4.0/).

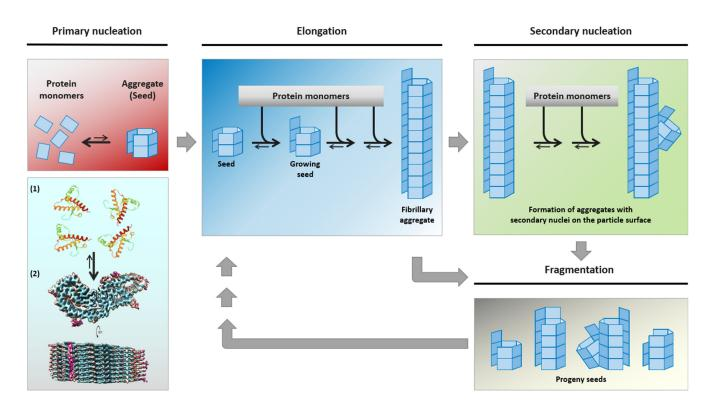

Figure 1. Mechanistic model of nucleation-dependent protein aggregation thought to underly the self-assembly and propagation of pathological αSyn<sup>PD</sup>, PrP<sup>TSE</sup> or other proteinaceous seeds in PD, TSE and further neurodegenerative protein aggregation diseases, respectively. Under certain conditions, (usually monomeric) protein conformers can spontaneously, or driven by genetic factors, assemble into  $\beta$ -sheet-rich aggregates that constitute self-replicative protein particles, or seeds. Such initial seed formation, referred to as primary nucleation, is controlled by a high kinetic barrier. Primary nucleation is exemplarily depicted for hamster PrP, schematically showing the aggregation of PrP monomers (1, [7]) into a PrP<sup>TSE</sup> seed (2, [8]). Once proteinaceous seeds have been endogenously formed, or exogenously entered the organism, they can swiftly recruit and attach further monomers of their constitutive proteins. In this process of elongation, new aggregate mass is generated by the attachment of monomeric species to the ends of the seeding-active particles. Additionally, secondary nucleation may occur by the formation of new nucleation sites on the particle surface. When protein particles with primary or secondary nucleation sites fragment into smaller aggregates, progeny seeds enter the replication cycle and further propagate the pathological protein state. The figure was produced, with modifications, following a previously published template [4] in consideration of Meisl et al. [9]. Credits for mounted image components: (1) https://www.rcsb.org/structure/4YXL (accessed on 16 July 2021): crystal structure of Syrian hamster prion protein complexed with POM1 FAB is licensed under the PDB Privacy and Usage Policy, and (2) https://www.biorxiv.org/content/10.1101/2021.02.14.431014v2 (accessed on 16 July 2021): structure of an infectious mammalian prion is licensed under the Creative Commons CC0 1.0 Universal (CC0 1.0) Public Domain Dedication.

Pathological accumulation of  $\alpha$ Syn<sup>PD</sup> in the brain is accompanied by a progressive loss of dopaminergic neurons in the substantia nigra pars compacta, causing a reduction of the neurotransmitter dopamine and thereby affecting neurological feedback loops in the basal ganglia. This results in the manifestation of PD-typical motor deficits such as tremor, bradykinesia, rigor and postural instability [10].

However,  $\alpha$ Syn<sup>PD</sup> aggregates do not exclusively occur in the central nervous system (CNS) but have been detected, too, in the enteric nervous system (ENS) of the gastrointestinal (GI) tract of PD patients. Concomitantly with this, PD is associated with nonmotor symptoms that often manifest prodromally in the GI tract, e.g., in the form of constipation or reduced peristalsis [11]. This gave rise to hypothesize both a link between clinical PD manifestations in the GI tract and brain, and  $\alpha$ Syn<sup>PD</sup> pathologies in these tissues as a cause for these disease symptoms [12,13]. The idea of a gut–brain axis in PD was put forward by Braak and colleagues who in 2003 had presented a staging system for PD according to identified patterns of  $\alpha$ Syn<sup>PD</sup> deposition in autopsy cases [14]. Based on this staging system they proposed that a pathogen, first considered as a neurotropic virus and later increasingly emphasized as misfolded and aggregated  $\alpha$ Syn with prion-like properties, propagates from initial foci in the ENS retrogradely via efferent fibres of the vagus nerve to the dorsal motor nucleus of the vagus nerve (DMV, elsewhere also abbreviated as DMNV) in the brain stem, and from there further on to other cerebral target sites including the substantia nigra [15]. Together with a second proposed spreading pathway for  $\alpha$ Syn<sup>PD</sup> pathology, from the nasal cavity via the olfactory bulb into the temporal lobe, the concept became known as the dual-hit hypothesis of PD [16,17].

A precedent for a vagal gut–brain axis mediating brain invasion by proteinaceous seeds or seeding from the GI tract had been revealed for peroral prion infections several years before Braak and colleagues presented their concept. Prions are infectious self-replicating protein seeds that are thought to essentially consist of pathologically misfolded and aggregated conformational isomers of the cellular prion protein (PrP<sup>C</sup>), referred to as PrP<sup>Sc</sup> or PrP<sup>TSE</sup> [18,19]. They are the causative agents of transmissible spongiform encephalopathies (TSE), such as scrapie, bovine spongiform encephalopathy (BSE), chronic wasting disease (CWD) or Creutzfeldt–Jakob disease (CJD) and its BSE-derived variant (vCJD) [20].

The putative spread of aSyn<sup>PD</sup> pathology along the gut–brain axis and within the brain in PD, as well as the potentially prion-like properties of  $\alpha$ Syn<sup>PD</sup> seeds and their disputed role as a driver of clinical disease, have been summarized and discussed in numerous scientific articles and reviews over the past years [21–28]. However, only rarely and then mostly summarily has reference been made to the available original data and reports on the actual spread of prions along the gut–brain axis in peroral prion infections. This can be traced back even to the roots of the concept of a gut–brain axis in PD. Already, Braak and colleagues only indirectly and rudimentarily quoted the original findings on the propagation of prions along the gut–brain axis in peroral TSE infections that provided an obvious blueprint for their spreading model, particularly with regard to the retrograde axonal routing along the vagus nerve from the ENS to the DMV [15].

Such omission does not seem helpful for an optimal comparative evaluation of the available data on the spread of  $PrP^{TSE}$  and  $\alpha Syn^{PD}$  pathologies along the gut–brain axis in peroral prion infections and PD, respectively. In one of the few papers that include original literature on the gut-brain axis in peroral prion infections in somewhat more detail, the authors state "An important research goal is to elucidate the degree of similarity between pathophysiological processes in PD and those of true prion disease" [29]. In line with this approach, this article intends to provide a review of neural pathways along the gut-brain axis thought to mediate centripetal spread of PrP<sup>TSE</sup> and  $\alpha Syn^{PD}$  seeds or seeding from the alimentary tract to the CNS. Key findings obtained in this regard for authentic mammalian prions and PrPTSE will be summarized and compared with available data on PD-associated  $\alpha$ Syn forms. On this basis, similarities, dissimilarities, outstanding questions and possible future research directions will be highlighted. This review does not include findings on pathological  $\alpha$ Syn species from non-PD  $\alpha$ Syn aggregation diseases (e.g., dementia with Lewy bodies [DLB] or multiple system atrophy [MSA]), or on in vitro generated fibrillar or non-fibrillar  $\alpha$ Syn assemblies, because such  $\alpha$ Syn species may not necessarily share the pathophysiological properties of  $\alpha Syn^{PD}$  with respect to the hypothetized gut-brain axis in PD.

### 2. The Established Neural Gut-Brain Axis in Peroral Prion Infections

Early evidence for a centripetal spread of prion infection from the GI tract to the spinal cord via components of the enteric and autonomic nervous system was obtained in infectivity studies with mice that had been intragastrically challenged with scrapie [30]. The dynamics of the spread of perorally acquired prion infections from the GI tract to the spinal cord and brain were subsequently further elucidated in hamsters perorally exposed to the 263 K scrapie agent [31–36]. These studies used bioassays in animals for the detection of prion infectivity, as well as different techniques for the visualization of

PrP<sup>TSE</sup>, which was established in many studies as a reliable biochemical marker for TSE infectivity [31,33,37–41], to map the temporal–spatial spread of infection after a peroral challenge with prions. Throughout this review, the abbreviation PrP<sup>TSE</sup> will be used to collectively designate pathological forms of PrP associated with prion infection that can be detected in affected animals and humans by analytical methods such as immunohistochemistry (IHC) [32,42], Western blotting [31,43] or paraffin-embedded tissue blotting [44]. Western and paraffin-embedded tissue blotting detect partially proteinase K (PK)-resistant forms of PrP<sup>TSE</sup>, while IHC visualizes aggregated deposits of this protein.

Studies using the hamster model of peroral 263 K scrapie infection revealed, among other findings, that initial foci of PrP<sup>TSE</sup> deposition in the nervous system—and thus neuroinvasion—occurred in submucosal and myenteric ENS ganglia of the small intestine [32,34]. The small intestine (as with other parts of the gut and the stomach) is innervated, partly via ENS ganglia, by the vagus and splanchnic nerves, efferent fibres of which belong to the parasympathetic and sympathetic nervous system, respectively. This constitutes a dual neural gut–brain axis, along which the infection was conveyed directly or via the spinal cord, respectively, to the brain [32,33,35,36]. Low levels of prion infectivity could be directly detected in the cervical vagus nerve of clinically diseased hamsters perorally challenged with 263 K scrapie [32]. That the vagus nerve can harbour PrP<sup>TSE</sup> had already previously been found in hamsters intraperitoneally challenged with scrapie [45]. While these findings indicated the vagus nerve as a conduit for prion infectivity or PrP<sup>TSE</sup>, taken in themselves, they did not provide information on the direction of spread.

However, as reviewed in detail elsewhere [46], the centripetal spread of perorally acquired 263 K scrapie infection in hamsters was progressively deciphered [31–36], and revealed to ascend retrogradely via efferent fibres of the vagus and splanchnic nerves innervating the gut, to the DMV and commissural nucleus of the solitary tract in the medualla oblongata of the brain, and to the celiac/mesenteric ganglion complex and intermediolateral cell column (IML) in the thoracic spinal cord, respectively. In this context, it is noteworthy that the time window for the detection of PrP<sup>TSE</sup> pathology in the ENS only was obviously so narrow that it could not be hit in the hamster model. The ENS and DMV of hamsters that had been perorally challenged with identical doses of 263 K scrapie prions were still found to be immunohistochemically negative for PrP<sup>TSE</sup> at 45 and 56 days post infection (dpi), respectively, while both sites became practically simultaneously positive for  $PrP^{TSE}$  at 62/63 in two out of four (2/4) animals and at 60 dpi in 2/6 animals [32,47]. From the sites of cerebral and spinal neuroinvasion, the infection propagated, apparently along defined neuroanatomical projections and in a specific temporal-spatial sequence, within the brain and spinal cord [35]. In the latter, infection showed a bidirectional spread that included ascension to the brain. Centrifugal routing from the CNS appeared to be responsible for subsequent infection of sensory nodose and dorsal root ganglia of the vagus and splanchnic nerve circuitries, respectively, although a direct spread from the viscera along sensory fibres to the nodose and dorsal root ganglia could not be ruled out [32]. Detailed pictorial representations summarizing these findings on the spread of infection along the gut-CNS axis in hamsters perorally infected with scrapie have been provided by McBride et al. [32] or elsewhere [48].

Mostly identical or at least largely similar findings have been reported regarding the centripetal spread of prions from ENS ganglia to the brain and spinal cord via the vagus nerve circuitry (DMV of the vagus nerve–commissural nucleus of the solitary tract–nodose ganglia) and splanchnic nerve circuitry (celiac and mesenteric ganglion complex–IML–dorsal root ganglia), respectively, in perorally/alimentarily acquired scrapie of sheep [49–51], CWD of cervids [52,53], and BSE of cattle [54].

In light of additionally reported findings, some further refinements were made to the dual gut–brain spreading model of peroral prion infections. These include the identification of the sympathetic ganglia chain in cattle perorally challenged with BSE as an additional spreading pathway bypassing the spinal cord and mediating infection of the obex and DMV beside the vagus nerve [55]. In this study, it became evident again that, if at all, only a

very narrow time window existed in which PrP<sup>TSE</sup> pathology was already detectable in the ENS but not yet in the brain. Of eight animals whose ENS and brainstem were examined between 16 and 28 months post infection, only one was found to be affected in the ENS without detectable PrP<sup>TSE</sup> or infectivity in the obex or caudal medulla, respectively.

After foodborne infection of non-human primates (cynomolgus monkeys) with BSE prions, early infection of ENS ganglia was observed, but indications for brain invasion via the vagus nerve as typically seen in peroral prion infections of rodents and ruminants were found in only one monkey. In contrast, most macaques showed invasion of the CNS primarily at the level of the lumbar spinal cord, which was obviously mediated by anterograde spread along visceral afferents. PrP<sup>TSE</sup> accumulation in dorsal root ganglia preceded PrP<sup>TSE</sup> deposition in the corresponding dorsal horn, with initial accumulations in the substantia gelatinosa [56].

In vCJD patients, i.e., humans that acquired the infection presumably due to an alimentary exposure to BSE prions, PrP<sup>TSE</sup> was found in sympathetic celiac, superior mesenteric and stellate ganglia [57], as well as in dorsal root ganglia [58]. This supported a role for the sympathetic nervous system in prion propagation from the gut to the CNS. In one study on the neuropathology of vCJD, ENS ganglia and parasympathetic structures also showed positive imunohistochemical staining, but the author stressed that these findings need to be interpreted with caution [58].

Additionally to the described centripetal and centrifugal spreading pathways of the autonomic and peripheral sensory nervous system, the neural routing of TSE agents in peroral prion infections includes further aspects such as centrifugal spread from the CNS to muscles [59,60] and skin [61]. Furthermore, peroral TSE infections may also result in a blood-borne dissemination of prions from the periphery to the brain, as will be outlined in the following paragraph.

#### 3. Haematogenous Neuroinvasion of the Brain in Peroral Prion Infections

Comprehensive studies in scrapie- or BSE-infected sheep that included peroral infections have shown that the haematogenous route can represent a parallel or alternative pathway to cerebral neuroinvasion from the ENS via the autonomic nervous system [62]. Access of prions to the bloodstream after ingestion of TSE agents is thought to occur following invasion of and replication in components of the gut-associated lymphoid tissue (GALT), possibly among other pathways, via infected free-ranging lymphoid cells that cross to the efferent lymph in the cortical and paracortical sinuses of GALT-draining lymph nodes [46].

In cases of haematogenous prion spread, initial PrP<sup>TSE</sup> accumulation also consistently occurred in the DMV and its related circumventricular organ with a diminished blood– brain barrier (i.e., the area postrema) [63]. Therefore, special attention had to be paid to the presence or absence of pathological protein aggregates in circumventricular organs when interpreting findings of PrP<sup>TSE</sup> pathologies in the DMV in tracing studies. Experiments in hamsters on the neural gut–brain axis in peroral 263 K scrapie infections did not reveal any evidence for haematogenous spread of infection to the brain. PrP<sup>TSE</sup> was not detected early in infection at sites with an impaired blood–brain barrier, such as the area postrema [35] or the choroid plexus [32]. In addition, routing via the blood would not be consistent with the observed temporal–spatial pattern of PrP<sup>TSE</sup> targeting in the autonomic nervous system, spinal cord and brain [32].

#### 4. The Postulated Neural Gut-Brain Axis in Parkinson's Disease (PD)

Starting in 2003, Braak and colleagues reported a pathological staging system for PD, which was based on an identified temporal–spatial pattern of LB and LN pathology that could be apparently well aligned with the course of the disease [14,64]. The authors reported that cerebral Lewy pathology (LP) in PD initially occurs in the olfactory bulb and the DMV before propagating to other cerebral areas including the substantia nigra [14,15,64]. Their findings led Braak and colleagues to propose the "dual-hit" hypothesis postulating

that sporadic PD starts at two sites in the body, i.e., neurons of the nasal cavity and neurons of the ENS in the gut or stomach, due to exposure to an unknown neurotophic pathogen triggering LP [15–17]. From these sites, the LP stimulating agent was hypothesized to invade the brain in a specific temporal–spatial pattern, i.e., anterogradely along the olfactory tract to the temporal lobe and retrogradely along the vagus nerve to the DMV, respectively.

Braak and colleagues reasoned that the hypothesized neurotropic pathogen could possibly induce conformational changes in normal  $\alpha$ Syn molecules provoking their aggregation without becoming itself aggregated and integrated into the pathological  $\alpha$ Syn<sup>PD</sup> deposits, or that the pathogen could possess unconventional prion-like properties and might consist of misfolded  $\alpha$ Syn fragments [15]. The implication of a prion-like self-templated propagation of the pathological protein states in PD, together with the additional finding that pathological  $\alpha$ Syn<sup>PD</sup> aggregates can spread from neuron to neuron [65–68] delivered a plausible mechanistic basis for the proposed stereotypic temporal–spatial spread of  $\alpha$ Syn pathology in PD.

Once self-propagating  $\alpha$ Syn<sup>PD</sup> aggregates, or seeds, have been formed in such a scenario in olfactory and enteric neurons,  $\alpha$ Syn<sup>PD</sup> pathology further propagates in the nervous system by the spread of  $\alpha$ Syn seeding (that may or may not include a translocation of  $\alpha$ Syn seeds) in highly defined temporal–spatial patterns, apparently trans-synaptically, along established neuronal projections and circuits to the initial target areas in the brain. It has been demonstrated in animal experiments that vagal axons and terminals from preganglionic efferent neurons located in the DMV show immunoreactivity for  $\alpha$ Syn, and that the latter neurons have synaptic contacts with  $\alpha$ Syn-positive neurons in the myenteric plexus of both the stomach and duodenum [69]. This supports the vagus nerve as an  $\alpha$ Syn-expressing parasympathetic pathway for the retrograde propagation of  $\alpha$ Syn pathology from the ENS to the CNS.

LB and LN have also been detected in sympathetic preganglionic neurons in the IML of the spinal cord, and in postganglionic neurons of the celiac ganglion in early stages of PD [70–72]. Thus, an additional spreading pathway of  $\alpha$ Syn pathology to the CNS is conceivable by retrograde axonal propagation along the splanchnic nerve to postganglionic sympathetic neurons in the prevertebral celiac ganglion. From there, invasion of the spinal cord may occur via further retrograde spread to preganglionic sympathetic neurons in the IML [73]. Klingelhoefer and Reichmann [74] concluded in a comprehensive review paper on the topic that "Current evidence indicates that PD pathology that involves alpha-synuclein propagates from the ENS by trans-synaptic cell-to-cell transmission through sympathetic and parasympathetic nerves to the DMNV and IML into the CNS". This seems to suggest a nearly perfect cross-match with the spread of PrP<sup>TSE</sup> pathology along the dual gut–brain axis in peroral prion infections. At first glance, such conclusion appears also striking when looking at pictorial representations of the neural spreading pathways of PrP<sup>TSE</sup> and  $\alpha$ Syn<sup>PD</sup> pathologies suggested to operate in peroral prion infections [32,48] and PD [15,74,75], respectively (Figure 2). However, is this really how the facts are?

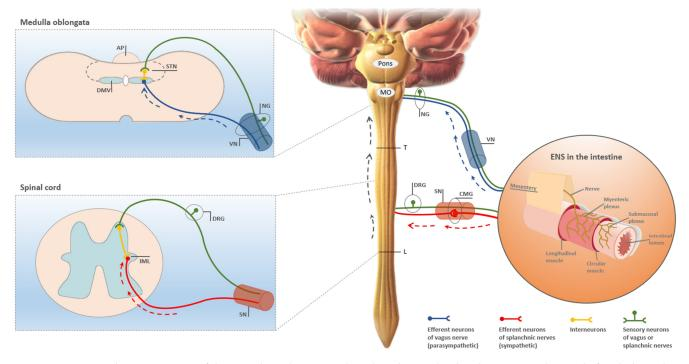

Figure 2. Pictorial representation of the neural gut-brain axis thought to be involved in the centripetal spread of pathological protein aggregation from the intestine to the CNS in both peroral prion infections as well as PD. As established in great detail for perorally acquired TSE early spread of prions and PrP<sup>TSE</sup> pathology to the CNS occurs from ENS ganglia in a retrograde direction along parasympathetic and sympathetic efferents of the vagus and splanchnic nerves, to the DMV in the medulla oblongata and the IML in the spinal cord, respectively (reviewed in: [46,48]). A similar concept was subsequently proposed for the propagation of LP in PD from enteric ganglia in the gastrointestinal tract to the CNS, initially with respect to parasympathetic and later also with respect to sympathetic spreading pathways [14,73,76]. Dashed blue and red arrows indicate retrograde spread via efferent parasympathetic or sympathetic projections of the vagus or splanchnic nerves, respectively, for both peroral prion infections and PD. Dashed grey arrows mark spinal ascension of PrPTSE pathology or LP to the brain following invasion of the IML at thoracic spinal cord levels of splanchnic innervation [46,73]. The figure was produced, with modifications, following templates from McBride et al. [32] and Mabbott and MacPherson [48]. Credits for mounted image components: "Blausen 0838 Sympathetic Innervation" and "Blausen 0703 Parasympathetic Innervation" by Bruce Blaus are licensed under the Creative Commons Attribution 3.0 Unported License (CC BY 3.0); "Anatomic structure of enteric plexus" (image ID FK8KPF) is licensed by Alamy Limited (Abingdon, UK, invoice number IY01945617). AP, area postrema; CMG, celiac or mesenteric ganglion; DMV, dorsal motor nucleus of the vagus nerve; DRG, dorsal root ganglion; ENS, enteric nervous system; IML, intermediolateral cell column; L, border between thoracic and lumbar spinal cord; MO, medulla oblongata; NG, nodose ganglion; SN, splanchnic nerves; STN, solitary tract nucleus; T, border between cervical and thoracic spinal cord; VN, vagus nerve.

# 5. Is There a Neural Gut–Brain Axis in PD? Pros, Cons and Insights from Peroral Prion Infections

Before comparing the temporal–spatial spreading of  $PrP^{TSE}$  and  $\alpha Syn^{PD}$  pathologies, i.e., of the propagation of  $PrP^{TSE}$  and  $\alpha Syn^{PD}$  seeds or seeding, along the gut–brain axis in peroral prion infections and PD, respectively, fundamental differences with regard to the diseases must be pointed out.

First, TSE can be transmitted and are partly even contagious (e.g., ovine scrapie or cervid CWD), whereas PD is generally assumed to be non-transmissible, at least not as a fullblown syndrome. Thus, while PD-associated  $\alpha$ Syn<sup>PD</sup> seeds share nucleation-dependent protein aggregation as the molecular mechanism of their origin and propagation with PrP<sup>TSE</sup> seeds, they lack the latter's obvious clinical infectiousness. Particularly, the role of LP-associated and other forms of  $\alpha$ Syn<sup>PD</sup> as a pathogenic driver of neuronal dysfunction, death of nerve cells and symptomatic disease is still less reliably established, and more controversially discussed, than that of PrP<sup>TSE</sup> for prion diseases. Second, when comparing the spread of PrP<sup>TSE</sup> and  $\alpha$ Syn<sup>PD</sup> pathology along the gutbrain axis, a further discrepancy needs to be considered. For the mapping of spreading patterns in peroral prion infections PrP<sup>TSE</sup> itself was used as a tracer. In contrast, the concept of the gut-brain axis in PD was derived less from an analysis of  $\alpha$ Syn<sup>PD</sup> pathology as a whole, but mainly based on the detection of LB and LN. However, several different studies have demonstrated that neuritic  $\alpha$ Syn pathology is much more abundant than perikaryal inclusions in different  $\alpha$ Syn aggregates were found to not be localized in LB or LN but at presynapses in the form of much smaller micro-deposits [2,80]. This raises the fundamental question as to whether the spread of  $\alpha$ Syn<sup>PD</sup> seeds or seeding along the gut-brain axis in PD can be reliably concluded from identified patterns of LP.

The assumption of an ascending vagal pathway conveying brain invasion of  $\alpha \text{Syn}^{\text{PD}}$  pathology from the ENS is based on the following factors according to the essence of Braak's concept: (i) that the DMV is an initial site of  $\alpha \text{Syn}^{\text{PD}}$  pathology in the brain, (ii) that  $\alpha \text{Syn}^{\text{PD}}$  pathology in the ENS should basically precede that in the DMV, and (iii) that the vagus nerve can contain and act as a conduit for  $\alpha \text{Syn}^{\text{PD}}$ .

### 5.1. Studies Based on Human Tissues and Epidemiological Data

Braak and colleagues derived their concept from the postmortem examination of deceased humans. Therefore, they could not draw on definite longitudinal information, i.e., hard data on the evolution of LP as a function of time. This represents a noteworthy difference to the highly controlled cause-effect studies in animals that elucidated the neural gut-brain axis of PrPTSE propagation in peroral prion infections. Rather, longitudinal relationships had to be inductively concluded by Braak and colleagues on the basis of plausible but partly unverified assumptions. This could provide an explanation for the fact that subsequent studies delivered differing results in that only about half of the examined PD patients were found to show patterns of LP that were consistent with Braak's staging system [81–83], with some patients having been apparently free of detectable LP [84]. Attems and Jellinger reported based on the examination of 60 cases that about 18% did not follow the Braak staging scheme, and that in about 8%, the DMV was not involved despite definite aSyn inclusions in other brainstem or even cortical regions [85]. That the DMV was not displaying LP in some cases led these authors to the conclusion that it is not an obligatory transfer or trigger site in PD. Further reports in support or against Braak's staging hypothesis for PD have been recently reviewed by Jellinger [86] with the conclusion that the validity of this staging concept warrants further studies in regard to various subtypes of PD.

Apparently more critical with respect to Braak's hypothesis is that comprehensive postmortem studies could not confirm its interpretation of the relative prevalence, and thus the implied temporal sequence, of  $\alpha$ Syn<sup>PD</sup> pathology in the ENS and brain. Beach and colleagues [27,87] reported, that they "did not find a single case in which LB and LN were present in the peripheral autonomic networks (including the ENS) but not in the CNS" in a neuropathological survey of 417 autopsy cases. After these authors had expanded their data collection based on more than 600 whole-body autopsies, they still failed to identify a case in which the ENS or other parts of the peripheral nervous, but not the brain, exhibited LP [27].

However, as pointed out by Borghammer and Van Den Berge [88], the time window for the identification of  $\alpha \text{Syn}^{\text{PD}}$  pathology in the ENS without involvement of the brain stem may be quite narrow and possibly comprises only a few weeks. As these authors stated, "initially highly localized gut pathology could immediately propagate to the DMV, giving rise to the first CNS pathology, and thereby disqualifying this patient from being categorized as a gut-only case". Finding individuals with gut-only  $\alpha \text{Syn}^{\text{PD}}$  pathology could therefore be difficult. In light of similar findings described above for peroral prion infections in hamsters and cattle, this seems to be a valid point. However, as long as the lack of human gut-only cases highlighted by Beach and colleagues [27] is not eliminated or compensated by other findings conclusively proving Braak's postulated sequence of events, there basically remain at least three logical alternatives: (i)  $\alpha$ Syn<sup>PD</sup> pathology in PD starts simultaneously at different sites of the nervous system (e.g., in the ENS and DMV), (ii)  $\alpha$ Syn<sup>PD</sup> pathology in the ENS precedes that in the brain, or (iii)  $\alpha$ Syn<sup>PD</sup> pathology in the brain predates that in the ENS. This would also leave it uncertain as to whether  $\alpha$ Syn<sup>PD</sup> pathology spreads along the vagus nerve centripetally, centrifugally, bi-directionally or at all.

While phosphorylated  $\alpha$ Syn<sup>PD</sup> histopathology had been detected in the vagus nerve of PD patients [89], the involvement of the vagus nerve in the development of PD was further examined in two studies that analyzed the effect of full truncal vagotomy (performed in patients for the treatment of peptic ulcer) on the risk of developing the disease. Statistical analyses using data from Danish registries indicated that full truncal vagotomy was associated with a decreased risk for subsequent development of PD, suggesting that the vagus nerve may be critically involved in PD pathogenesis [90]. Similarly, a study based on nationwide Swedish registers found suggestive evidence for a potential protective effect of truncal vagotomy against PD development [91]. However, when the Danish dataset was independently reanalyzed by a Norwegian research group with different patient categorization and methods for statistical analysis, these authors came to the conclusion "that it remains to be shown that vagotomy reduces the risk of having PD" [92].

Drawing definitive conclusions from these epidemiological studies is additionally complicated by a possible secondary effect of vagotomy, i.e., retrograde degeneration of neurons in the DMV [93–95]. Considering the observed haematogenous spread of prions to the DMV described above for specific paradigms of perorally acquired TSE, this brain region could hypothetically also provide an invasion site for  $\alpha$ Syn<sup>PD</sup> pathology not only after neural but possibly also after haematogenous spread. Although to the best of the author's knowledge there has been no evidence reported so far that  $\alpha$ Syn<sup>PD</sup> enters the blood stream from GI tissue, such a scenario cannot be ruled out yet with absolute certainty. Vagotomy and associated retrograde degeneration of DMV neurons could then theoretically disrupt both parasympathetic and blood-borne neuroinvasion of the DMV. In this case, demonstrating a protective effect of vagotomy on subsequent development of PD would not be sufficient to prove that the vagus nerve is critically involved in the pathogenesis of the disease.

### 5.2. Studies in Animals

Perorally acquired prion infections can be accurately modelled and studied in detail in a variety of wild-type animal models, including rodents, ruminants and primates. For PD, however, neither wild-type nor transgenic animal models accurately mimicking the disease exist. While the causative neurotropic pathogens of TSE, prions, are considered as reliably established, the situation with PD is substantially different. The identity of the neurotropic pathogen in PD postulated by Braak and colleagues is unclear. If one assumes this pathogen to be composed of prion-like  $\alpha$ Syn<sup>PD</sup> particles and sets aside the open question of whether pathological forms of PD-associated  $\alpha$ Syn are the causative drivers of the disease at all, one faces the problem of how to test Braak's concept on the centripetal spread of LP in animal models none of which realistically replicates the disease. Several different studies addressed this challenge by trying to trace the spread of  $\alpha$ Syn aggregates and  $\alpha$ Syn pathology from the GI tract to the CNS. For this purpose, materials containing pathological  $\alpha$ Syn species from patients with  $\alpha$ -synucleinopathies or in vitro generated fibrillar or non-fibrillar  $\alpha$ Syn assemblies, were injected into the stomach or gut wall of laboratory animals as reviewed elsewhere [26,96]. While elegantly designed and delivering important results, the actual probative value of these studies with respect to Braak's hypothesis on the gut-brain axis in PD is questionable.

First, non-PD  $\alpha$ Syn species used in such tracing studies may not necessarily share the structural and biological properties of  $\alpha$ Syn<sup>PD</sup>. Therefore, tracing results obtained with aggregated  $\alpha$ Syn species other than those from PD patients cannot be straightforwardly

extrapolated to the postulated gut–brain axis in PD and are therefore not included in this review. Second, tracing studies using authentic  $\alpha$ Syn<sup>PD</sup> species from PD patients have not been performed in non-invasive ways as this was carried out by simple feeding of prion-contaminated foodstuffs to study the spread of peroral TSE infections [46,48]. Rather, inoculates containing  $\alpha$ Syn<sup>PD</sup> were administered by injection into the stomach and/or intestinal wall [97,98].

One study by Holmqvist et al. [97] using invasive GI exposure of rodents to  $\alpha$ Syn<sup>PD</sup> provided strong evidence that PD-associated  $\alpha$ Syn aggregates injected into the intestinal wall were transported retrogradely via the vagus nerve to the DMV. However, due to its very design, this study was not able to do so for a natural route of exposure such as that postulated by Braak and colleagues, and underlying peroral prion infections. Furthermore, GI injection of tissue lysates or other materials containing  $\alpha$ Syn<sup>PD</sup> may result in an artificial invasion of the blood stream and subsequent haematogenous spread to the brain with possible invasion of circumventricular organs and the DMV, as suggested by experiences from the prion field. However, control experiments effectively ruling out such haematogenous spread of their inoculums were not reported by the authors. This suggests to interpret the detection of  $\alpha$ Syn staining in the DMV by Holmqvist et al. only cautiously as evidence for neural propagation along the vagus nerve. Irrespective of whether invasion of the DMV in the rats of this study occurred via the vagus nerve or blood stream, it should be also noted, as already suggested by Lionnet et al. [27], that there was no evidence for further propagation of  $\alpha$ Syn pathology in this brain region.

A second study addressing the spread of  $\alpha$ Syn pathology after enteric injection of  $\alpha$ Syn<sup>PD</sup> containing LB extracts from patients with PD was recently reported by Arotcarena et al. [98]. These authors found in baboon monkeys indications for a bidirectional spread via the blood circulation of pathological  $\alpha$ Syn species between the ENS and CNS. Notably, Arotcarena et al. did not find pathological  $\alpha$ Syn lesions in the vagus nerve or DMV and concluded that these neuroanatomical sites were not involved in the observed spread of  $\alpha$ Syn pathology in the used animal model. However, since the model animals used in this study did not show any formation of LB or LN, even after intrastriatal injection of  $\alpha$ Syn<sup>PD</sup> containing LB extracts, they do not seem to provide an ideal experimental paradigm for testing Braak's hypothesis on the vagal spread of LP. Rather,  $\alpha$ Syn pathology in this model was immunohistochemically characterized by pathological phosphorylation of  $\alpha$ Syn at serine 129 (pSer129  $\alpha$ Syn) and increased IHC staining intensities of pSer129  $\alpha$ Syn species in different brain regions, with the authors concluding cautiously that "enteric injection of LB-enriched fractions might induce  $\alpha$ -synuclein pathology throughout the nigrostriatal tract, similar to that observed after striatal injection".

Thus, taken together, the available data from animal studies do not support and allow to delineate gut-brain spreading scenarios of  $\alpha Syn^{PD}$  pathology as clearly as it has been achieved for PrP<sup>TSE</sup> in peroral prion infections of animals. For this reason, Braak's hypothesis cannot be robustly validated based on the data from animal experiments reported so far. Whether this will be possible in the future is a fundamental question not only because of the lack of accurate animal PD models already mentioned above. To date, stimulation of LP by injected a Syn<sup>PD</sup>-containing inoculums has only been observed in one animal study (in the form of LN) [99]. Otherwise, either only the induction of diffuse pathological  $\alpha$ Syn accumulations containing phosphorylated  $\alpha$ Syn species [98,100] or no  $\alpha$ Syn pathology at all [101] have been detected in the brain of recipient animals after enteric or intracerebral injection of such test materials. Furthermore, other than LB extracts purified from postmortem PD brain tissue [100], peripheral  $\alpha$ Syn<sup>PD</sup> aggregates prepared from sympathetic stellate ganglia of PD patients did not stimulate pSer129 αSyn pathology after intracerebral injection into wildtype mice [102]. While the latter findings do not necessarily challenge Braak's hypothesis since the used mouse model did not develop LB or LN at all and the injected peripheral  $\alpha Syn^{PD}$  preparations had not been purified from the ENS, they fit the notion that  $\alpha$ Syn<sup>PD</sup> seeds represent in several respects a much more challenging subject for neuroanatomical tracing studies than PrPTSE of prion diseases.

#### 6. Conclusions

# 6.1. Does the Concept of a Neural Gut–Brain Axis of Pathological Protein Aggregation Hold in PD and Which Alternative or Complementary Hypotheses Are Being Discussed?

The hypothesis of a neural gut–brain axis mediating stereotypical spread of pathological prion-like protein aggregation in Parkinson's disease, which originated from the work of Braak and colleagues as referenced above, has undergone a remarkable development in the past few years and triggered an ongoing multifaceted and controversial discussion [27–29,74,96,103]. A comparison with its counterpart, the concept of a dual neural gut–brain axis in peroral prion infections, shows that the robustness of the evidence for centripetal spread of  $\alpha \text{Syn}^{\text{PD}}$  or  $\text{PrP}^{\text{TSE}}$  pathology along the gut–brain axis in PD and peroral prion infections, respectively, is substantially stronger for the latter. As outlined, this is due in large part to the disparity in the availability of non-invasive accurately disease-mimicking animal models for detailed cause–effect studies on the spread of  $\text{PrP}^{\text{TSE}}$  and  $\alpha \text{Syn}^{\text{PD}}$  pathology from the ENS to the brain.

The fact that research into the neural gut–brain axis of pathological protein aggregation has faced and still faces much greater difficulties and challenges with respect to PD than it did for peroral prion infections readily explains the limitations and shortcomings pointed out above for pathophysiological PD studies conducted in this field. With the technology where it is today, and when the data and their underlying studies presented in this review are considered in their entity, this author feels it too early to judge whether the balance of evidence and plausibility is more in favour of a neural gut–brain axis of spreading  $\alpha$ Syn<sup>PD</sup> pathology in cases of PD than against it.

That said, this conclusion requires further consideration. Braak's staging system of LB pathology does not hold for all PD patients [26,104]. While this does not compromise the staging system per se, it challenges its general validity for PD and that of the dual-hit hypothesis postulating centripetal neural spread of LB pathology from the GI tract and nasal cavity to initial target sites in the brain. It has been suggested that in some cases of PD, the initial  $\alpha$ Syn<sup>PD</sup> pathology may occur in peripheral nerve terminals, whereas in other cases, the formation and deposition of  $\alpha$ Syn<sup>PD</sup> starts in the brain [105]. Accordingly, Borghammer et al. [88] proposed that PD can be possibly divided into a PNS-first and a CNS-first subtype, depending on the location of the initial  $\alpha$ Syn<sup>PD</sup> pathology. If so, the vagus nerve (and possibly also spinal-sympathetic projections) could theoretically mediate both centripetal and centrifugal spread of  $\alpha$ Syn<sup>PD</sup> pathology to and from the brain, respectively. Detection of  $\alpha$ Syn<sup>PD</sup> in peripheral tissues (e.g., the GI tract) would not then necessarily indicate starting points of  $\alpha$ Syn<sup>PD</sup> pathology [105].

An alternative hypothesis proposed to explain apparently centripetal spreading patterns of  $\alpha$ Syn<sup>PD</sup> pathology in PD holds that these could result from a "simultaneous and concomitant susceptibility to disease mechanisms of neurons in both the CNS and the ENS" [96]. In that case, LP and other  $\alpha$ Syn<sup>PD</sup> pathology would be governed by cellautonomous or regionally autonomous mechanisms [28], rather than by neurally spreading  $\alpha$ Syn<sup>PD</sup> agents. In such a scenario, differences in the intrinsic cellular vulnerability for  $\alpha$ Syn<sup>PD</sup> pathology would make specific populations of neurons less fit for  $\alpha$ Syn<sup>PD</sup> clearance, or on the other hand, more susceptible to the formation of pathological  $\alpha$ Syn aggregates [26,106]. In this context, it has been suggested that if neural trans-synaptic spread of  $\alpha$ Syn<sup>PD</sup> pathology along the gut–brain axis occurs in PD, it is gated, or modulated, by cellor regionally autonomous mechanisms [28] and is likely to provide only one of several pathways possibly involved in the initiation and propagation of PD pathophysiology [105].

In any case, the unresolved challenges and open questions pointed out in this review suggest caution with regard to definitive conclusions on the neural gut–brain axis of pathological protein aggregation in PD and highlight the need to invest in further research into this important topic. Several different approaches for this are outlined in the following.

#### 6.2. Possible Future Directions of Research

Animal models for PD available so far are not as realistic, powerful or robust as those for perorally acquired TSE. The significantly lower transmission efficacy of  $aSyn^{PD}$  seeds compared to prions substantially adds to this deficit. Thus, solid conclusions are more difficult to draw from studies in animals on the neural gut–brain axis in PD than in peroral prion infections. It remains to be seen whether further refined animal models or experimental designs can overcome this fundamental problem in the future. However, if animal studies will be used to further test Braak's hypothesis on the gut–brain axis in PD, it seems advisable to focus particularly on  $\alpha Syn^{PD}$  from PD patients. For the reasons outlined above, this seems to be more relevant and promising for the validation of the hypothesis than, for example, studies with "synthetic" fibrillar or non-fibrillar aggregates of recombinant  $\alpha Syn$ , or with pathological  $\alpha Syn$  species from patients with non-PD  $\alpha Syn$  aggregation diseases (e.g., DLB or MSA). Notwithstanding this, the latter approaches have achieved important insights and may further do so in the future.

Prospectively, human organoids provide a complement or alternative to animal models in studies on the neural gut–brain axis in PD. Human cerebral organoids have been recently reported as a novel biological infection model for human prion diseases [107,108] and the generation, from human pluripotent stem cells, of 3D neuromuscular organoids forming functional neuromuscular junctions was described by Faustino Martins et al. [109]. If PDlike  $\alpha$ Syn aggregation could be seeded and propagated in neuro-intestinal or neuro-gastric human organoids, this may open new avenues for research on PD as a whole, and the neural gut–brain axis of the disease in particular.

Ideally, however, the trans-neuronal spreading proposed by Braak and others of  $\alpha$ Syn<sup>PD</sup> pathology via neuroanatomical pathways of the autonomic nervous system from the GI tract to the brain would be directly proven or rejected in humans. Important auxiliary evidence in this context could be obtained from epidemiological analyses of whether specific types of colectomies are associated with a reduced risk for the development of PD [105]. Similarly, it would be interesting to investigate whether colonoscopy for colorectal cancer screening, a preventive health measure in which persons with incipient PD should not be statistically overrepresented, shows an association with PD [110]. This could help to preventively address transfer risks and precautionary strategies with respect to a theoretically conceivable transmission of  $\alpha$ Syn<sup>PD</sup> seeding activity from the ENS of one person to that of another via endoscopes. At the same time, it might be also clarified whether  $\alpha$ Syn<sup>PD</sup> seeds are being transmitted in this way in real life and subsequently spread and act in recipients as would be expected according to Braak's concept for such a transfer scenario.

In addition to such epidemiological studies, novel lab analytical research approaches for the examination of PD patients or biological sample materials from them might shed further light on the neural gut–brain axis in PD. In vivo imaging using radiotracers and positron emission tomography (PET) provided an innovative approach to demonstrate a loss of sympathetic and parasympathetic nerve terminal function in Parkinson's disease [111], but this examination method did not track  $\alpha$ Syn<sup>PD</sup> itself. Here, the development of specific ligands for in vivo monitoring of the distribution of pathological  $\alpha$ Syn<sup>PD</sup> species and its evolution over time, for example by longitudinal PET imaging, would provide a further advanced but technically very challenging approach [27].

A quantitative mapping of the temporal–spatial course of the distribution of  $\alpha$ Syn<sup>PD</sup> seeding activity in humans using highly sensitive real-time quaking induced conversion (RT-QuIC) [112–115] or protein misfolding cyclic amplification (PMCA) [116] assays could also provide important contributions to the elucidation of neuroanatomical spreading pathways of  $\alpha$ Syn pathology in PD.  $\alpha$ Syn<sup>PD</sup> seeding activity is assumed to constitute the molecular driver underlying the propagation and spatial spread of pathological  $\alpha$ Syn aggregation in PD. As such, it appears as a fundamental and primary indicator for the elucidation of  $\alpha$ Syn<sup>PD</sup> routing pathways covering both LP-associated as well as synaptic  $\alpha$ Syn<sup>PD</sup> seeds. In principle, analyses on the distribution and spread of  $\alpha$ Syn<sup>PD</sup> seeding

activity by RT-QuIC or PMCA should be feasible with cryopreserved postmortem tissue as well as with tissue from living donors. Fixed tissue can be also analysed for  $\alpha$ Syn<sup>PD</sup> seeding activity by RT-QuIC, but possibly with reduced sensitivity, as a recent report suggests [117]. Microdissection of specific tissue areas of interest could further refine such analyses.

In perorally acquired TSE initial peripheral neuroinvasion is thought to be essentially mediated by spread of  $PrP^{TSE}$  pathology from the gut-associated lymphoid tissue (GALT) to the ENS [46,48], and the need for further investigating the involvement of the GALT in PD pathogenesis has been recently highlighted, specifically with reference to prion diseases [105]. Therefore, GALT specimens and other components of the lymphoreticular system (LRS) from PD patients should be included in tracking studies for  $\alpha Syn^{PD}$  seeding activity.

By pursuing the suggested approach of RT-QuIC or PMCA analyses, snapshot representations from postmortem tissues may allow for a systematic deconvolution of the temporal–spatial course of the occurrence of seeding activity, and thus  $\alpha$ Syn<sup>PD</sup> seeds, in different compartments of the gut–brain axis. Concomitantly, longitudinal studies on the development of  $\alpha$ Syn<sup>PD</sup> pathology in the ENS could be performed in patients who undergo regular gastroscopy or colonoscopy with biopsy sampling for disease monitoring or treatment. This would possibly also help to settle the controversy on reports claiming the detection of pathological  $\alpha$ Syn<sup>PD</sup> deposits in colonic and other gastro-intestinal biopsies years before the onset of PD motor symptoms [27]. That detection of  $\alpha$ Syn<sup>PD</sup> seeding activity by RT-QuIC assay in GI tissue from the stomach or colon of PD patients is feasible has been recently demonstrated in two independent studies [99,115]. Thus, using the relatively new and powerful analytical tools of RT-QuIC or PMCA for the quantitative detection of  $\alpha$ Syn<sup>PD</sup>-associated seeding activity in human postmortem tissues and bioptic samples may open new perspectives on both the neural gut–brain axis of pathological protein aggregation and the ultrasensitive diagnostic detection of  $\alpha$ Syn<sup>PD</sup> seeds in PD.

Funding: This research received no external funding.

Institutional Review Board Statement: Not applicable.

Informed Consent Statement: Not applicable.

Data Availability Statement: Not applicable.

Acknowledgments: The author thanks the Robert Koch Institute for excellent working conditions over more than 25 years.

Conflicts of Interest: The author declares no conflict of interest.

#### References

- 1. Dickson, D.W. Parkinson's disease and parkinsonism: Neuropathology. *Cold Spring Harb. Perspect. Med.* **2012**, *2*, a009258. [CrossRef]
- 2. Schulz-Schaeffer, W.J. The synaptic pathology of alpha-synuclein aggregation in dementia with Lewy bodies, Parkinson's disease and Parkinson's disease dementia. *Acta Neuropathol.* **2010**, 120, 131–143. [CrossRef]
- 3. Come, J.H.; Fraser, P.E.; Lansbury, P.T., Jr. A kinetic model for amyloid formation in the prion diseases: Importance of seeding. *Proc. Natl. Acad. Sci. USA* **1993**, *90*, 5959–5963. [CrossRef] [PubMed]
- 4. Beekes, M.; Thomzig, A.; Schulz-Schaeffer, W.J.; Burger, R. Is there a risk of prion-like disease transmission by Alzheimer- or Parkinson-associated protein particles? *Acta Neuropathol.* **2014**, *128*, 463–476. [CrossRef] [PubMed]
- Oueslati, A.; Ximerakis, M.; Vekrellis, K. Protein Transmission, Seeding and Degradation: Key Steps for α-Synuclein Prion-Like Propagation. *Exp. Neurobiol.* 2014, 23, 324–336. [CrossRef]
- 6. Melki, R. Alpha-synuclein and the prion hypothesis in Parkinson's disease. Rev. Neurol. 2018, 174, 644–652. [CrossRef] [PubMed]
- Baral, P.K.; Swayampakula, M.; Aguzzi, A.; James, M.N. X-ray structural and molecular dynamical studies of the globular domains of cow, deer, elk and Syrian hamster prion proteins. J. Struct. Biol. 2015, 192, 37–47. [CrossRef] [PubMed]
- 8. Kraus, A.; Hoyt, F.; Schwartz, C.L.; Hansen, B.; Hughson, A.G.; Artikis, E.; Race, B.; Caughey, B. Structure of an infectious mammalian prion. *bioRxiv* 2021. [CrossRef]
- Meisl, G.; Rajah, L.; Cohen, S.A.I.; Pfammatter, M.; Šarić, A.; Hellstrand, E.; Buell, A.K.; Aguzzi, A.; Linse, S.; Vendruscolo, M.; et al. Scaling behaviour and rate-determining steps in filamentous self-assembly. *Chem. Sci.* 2017, *8*, 7087–7097. [CrossRef] [PubMed]

- 10. Antony, P.M.; Diederich, N.J.; Krüger, R.; Balling, R. The hallmarks of Parkinson's disease. FEBS J. 2013, 280, 5981–5993. [CrossRef]
- 11. Liddle, R.A. Parkinson's disease from the gut. *Brain Res.* **2018**, *1693*, 201–206. [CrossRef] [PubMed]
- Schaeffer, E.; Kluge, A.; Böttner, M.; Zunke, F.; Cossais, F.; Berg, D.; Arnold, P. Alpha Synuclein Connects the Gut-Brain Axis in Parkinson's Disease Patients–A View on Clinical Aspects, Cellular Pathology and Analytical Methodology. *Front. Cell Dev. Biol.* 2020, *8*, 573696. [CrossRef] [PubMed]
- 13. Liu, S.Y.; Chan, P.; Stoessl, A.J. The underlying mechanism of prodromal PD: Insights from the parasympathetic nervous system and the olfactory system. *Transl. Neurodegener.* **2017**, *6*, 4. [CrossRef] [PubMed]
- 14. Braak, H.; Del Tredici, K.; Rüb, U.; de Vos, R.A.; Jansen Steur, E.N.; Braak, E. Staging of brain pathology related to sporadic Parkinson's disease. *Neurobiol. Aging* **2003**, *24*, 197–211. [CrossRef]
- 15. Braak, H.; Rub, U.; Gai, W.P.; Del Tredici, K. Idiopathic Parkinson's disease: Possible routes by which vulnerable neuronal types may be subject to neuroinvasion by an unknown pathogen. *J. Neural Transm.* **2003**, *110*, 517–536. [CrossRef]
- 16. Hawkes, C.H.; Del Tredici, K.; Braak, H. Parkinson's disease: A dual-hit hypothesis. *Neuropathol. Appl. Neurobiol.* **2007**, *33*, 599–614. [CrossRef]
- 17. Hawkes, C.H.; Del Tredici, K.; Braak, H. Parkinson's disease: The dual hit theory revisited. *Ann. N. Y. Acad. Sci.* 2009, 1170, 615–622. [CrossRef] [PubMed]
- 18. Brown, P.; Cervenakova, L. A prion lexicon (out of control). Lancet 2005, 365, 122. [CrossRef]
- 19. Prusiner, S.B. Prions. Proc. Natl. Acad. Sci. USA 1998, 95, 13363–13383. [CrossRef] [PubMed]
- 20. Prusiner, S.B. The prion diseases. Brain Pathol. 1998, 8, 499-513. [CrossRef]
- Tyson, T.; Steiner, J.A.; Brundin, P. Sorting out release, uptake and processing of alpha-synuclein during prion-like spread of pathology. J. Neurochem. 2016, 139 (Suppl. S1), 275–289. [CrossRef]
- 22. Grozdanov, V.; Danzer, K.M. Release and uptake of pathologic alpha-synuclein. Cell Tissue Res. 2018, 373, 175–182. [CrossRef]
- Volpicelli-Daley, L.; Brundin, P. Prion-like propagation of pathology in Parkinson disease. *Handb. Clin. Neurol.* 2018, 153, 321–335. [CrossRef] [PubMed]
- Karpowicz, R.J., Jr.; Trojanowski, J.Q.; Lee, V.M. Transmission of α-synuclein seeds in neurodegenerative disease: Recent developments. Lab. Investig. 2019, 99, 971–981. [CrossRef] [PubMed]
- 25. Steiner, J.A.; Quansah, E.; Brundin, P. The concept of alpha-synuclein as a prion-like protein: Ten years after. *Cell Tissue Res.* **2018**, 373, 161–173. [CrossRef] [PubMed]
- Killinger, B.A.; Kordower, J.H. Spreading of alpha-synuclein-relevant or epiphenomenon? J. Neurochem. 2019, 150, 605–611. [CrossRef] [PubMed]
- 27. Lionnet, A.; Leclair-Visonneau, L.; Neunlist, M.; Murayama, S.; Takao, M.; Adler, C.H.; Derkinderen, P.; Beach, T.G. Does Parkinson's disease start in the gut? *Acta Neuropathol.* **2018**, *135*, 1–12. [CrossRef]
- Surmeier, D.J.; Obeso, J.A.; Halliday, G.M. Parkinson's Disease Is Not Simply a Prion Disorder. J. Neurosci. 2017, 37, 9799–9807. [CrossRef] [PubMed]
- 29. Scheperjans, F.; Derkinderen, P.; Borghammer, P. The Gut and Parkinson's Disease: Hype or Hope? *J. Parkinsons Dis.* 2018, *8*, S31–S39. [CrossRef]
- 30. Kimberlin, R.H.; Walker, C.A. Pathogenesis of scrapie in mice after intragastric infection. Virus Res. 1989, 12, 213–220. [CrossRef]
- 31. Beekes, M.; Baldauf, E.; Diringer, H. Sequential appearance and accumulation of pathognomonic markers in the central nervous system of hamsters orally infected with scrapie. *J. Gen. Virol.* **1996**, 77, 1925–1934. [CrossRef]
- 32. McBride, P.A.; Schulz-Schaeffer, W.J.; Donaldson, M.; Bruce, M.; Diringer, H.; Kretzschmar, H.A.; Beekes, M. Early spread of scrapie from the gastrointestinal tract to the central nervous system involves autonomic fibers of the splanchnic and vagus nerves. *J. Virol.* **2001**, *75*, 9320–9327. [CrossRef]
- 33. Baldauf, E.; Beekes, M.; Diringer, H. Evidence for an alternative direct route of access for the scrapie agent to the brain bypassing the spinal cord. *J. Gen. Virol.* **1997**, *78*, 1187–1197. [CrossRef]
- 34. Beekes, M.; McBride, P.A. Early accumulation of pathological PrP in the enteric nervous system and gut-associated lymphoid tissue of hamsters orally infected with scrapie. *Neurosci. Lett.* **2000**, *278*, 181–184. [CrossRef]
- 35. Beekes, M.; McBride, P.A.; Baldauf, E. Cerebral targeting indicates vagal spread of infection in hamsters fed with scrapie. *J. Gen. Virol.* **1998**, *79*, 601–607. [CrossRef]
- 36. McBride, P.A.; Beekes, M. Pathological PrP is abundant in sympathetic and sensory ganglia of hamsters fed with scrapie. *Neurosci. Lett.* **1999**, 265, 135–138. [CrossRef]
- 37. McKinley, M.P.; Bolton, D.C.; Prusiner, S.B. A protease-resistant protein is a structural component of the scrapie prion. *Cell* **1983**, 35, 57–62. [CrossRef]
- Gabizon, R.; McKinley, M.P.; Prusiner, S.B. Purified prion proteins and scrapie infectivity copartition into liposomes. *Proc. Natl. Acad. Sci. USA* 1987, 84, 4017–4021. [CrossRef]
- 39. Bolton, D.C.; Rudelli, R.D.; Currie, J.R.; Bendheim, P.E. Copurification of Sp33-37 and scrapie agent from hamster brain prior to detectable histopathology and clinical disease. *J. Gen. Virol.* **1991**, *72*, 2905–2913. [CrossRef]
- 40. Rubenstein, R.; Merz, P.A.; Kascsak, R.J.; Scalici, C.L.; Papini, M.C.; Carp, R.I.; Kimberlin, R.H. Scrapie-infected spleens: Analysis of infectivity, scrapie-associated fibrils, and protease-resistant proteins. *J. Infect. Dis.* **1991**, *164*, 29–35. [CrossRef] [PubMed]

- Jendroska, K.; Heinzel, F.P.; Torchia, M.; Stowring, L.; Kretzschmar, H.A.; Kon, A.; Stern, A.; Prusiner, S.B.; DeArmond, S.J. Proteinase-resistant prion protein accumulation in Syrian hamster brain correlates with regional pathology and scrapie infectivity. *Neurology* 1991, 41, 1482–1490. [CrossRef] [PubMed]
- 42. Ironside, J.W.; McCardle, L.; Horsburgh, A.; Lim, Z.; Head, M.W. Pathological diagnosis of variant Creutzfeldt-Jakob disease. *APMIS* 2002, 110, 79–87. [CrossRef] [PubMed]
- Wadsworth, J.D.; Joiner, S.; Hill, A.F.; Campbell, T.A.; Desbruslais, M.; Luthert, P.J.; Collinge, J. Tissue distribution of protease resistant prion protein in variant Creutzfeldt-Jakob disease using a highly sensitive immunoblotting assay. *Lancet* 2001, 358, 171–180. [CrossRef]
- 44. Schulz-Schaeffer, W.J.; Tschoke, S.; Kranefuss, N.; Drose, W.; Hause-Reitner, D.; Giese, A.; Groschup, M.H.; Kretzschmar, H.A. The paraffin-embedded tissue blot detects PrP(Sc) early in the incubation time in prion diseases. *Am. J. Pathol.* **2000**, *156*, 51–56. [CrossRef]
- 45. Groschup, M.H.; Beekes, M.; McBride, P.A.; Hardt, M.; Hainfellner, J.A.; Budka, H. Deposition of disease-associated prion protein involves the peripheral nervous system in experimental scrapie. *Acta Neuropathol.* **1999**, *98*, 453–457. [CrossRef]
- 46. Beekes, M.; McBride, P.A. The spread of prions through the body in naturally acquired transmissbile spongiform encephalopathies. *FEBS J.* **2007**, 264, 588–605. [CrossRef]
- 47. Krüger, D.; Thomzig, A.; Lenz, G.; Kampf, K.; McBride, P.; Beekes, M. Faecal shedding, alimentary clearance and intestinal spread of prions in hamsters fed with scrapie. *Vet. Res.* **2009**, *40*, 4. [CrossRef] [PubMed]
- 48. Mabbott, N.A.; MacPherson, G.G. Prions and their lethal journey to the brain. Nat. Rev. Microbiol. 2006, 4, 201–211. [CrossRef]
- 49. van Keulen, L.J.; Schreuder, B.E.; Vromans, M.E.; Langeveld, J.P.; Smits, M.A. Pathogenesis of natural scrapie in sheep. *Arch. Virol. Suppl.* **2000**, *16*, 57–71. [CrossRef]
- 50. van Keulen, L.J.; Schreuder, B.E.; Vromans, M.E.; Langeveld, J.P.; Smits, M.A. Scrapie-associated prion protein in the gastrointestinal tract of sheep with natural scrapie. *J. Comp. Pathol.* **1999**, *121*, 55–63. [CrossRef]
- 51. van Keulen, L.J.; Vromans, M.E.; van Zijderveld, F.G. Early and late pathogenesis of natural scrapie infection in sheep. *APMIS* **2002**, *110*, 23–32. [CrossRef]
- 52. Sigurdson, C.J.; Spraker, T.R.; Miller, M.W.; Oesch, B.; Hoover, E.A. PrP(CWD) in the myenteric plexus, vagosympathetic trunk and endocrine glands of deer with chronic wasting disease. *J. Gen. Virol.* **2001**, *82*, 2327–2334. [CrossRef]
- 53. Fox, K.A.; Jewell, J.E.; Williams, E.S.; Miller, M.W. Patterns of PrPCWD accumulation during the course of chronic wasting disease infection in orally inoculated mule deer (Odocoileus hemionus). *J. Gen. Virol.* **2006**, *87*, 3451–3461. [CrossRef]
- 54. Hoffmann, C.; Ziegler, U.; Buschmann, A.; Weber, A.; Kupfer, L.; Oelschlegel, A.; Hammerschmidt, B.; Groschup, M.H. Prions spread via the autonomic nervous system from the gut to the central nervous system in cattle incubating bovine spongiform encephalopathy. *J. Gen. Virol.* 2007, *88*, 1048–1055. [CrossRef] [PubMed]
- 55. Kaatz, M.; Fast, C.; Ziegler, U.; Balkema-Buschmann, A.; Hammerschmidt, B.; Keller, M.; Oelschlegel, A.; McIntyre, L.; Groschup, M.H. Spread of classic BSE prions from the gut via the peripheral nervous system to the brain. *Am. J. Pathol.* 2012, *181*, 515–524. [CrossRef] [PubMed]
- Holznagel, E.; Yutzy, B.; Kruip, C.; Bierke, P.; Schulz-Schaeffer, W.; Löwer, J. Foodborne-Transmitted Prions From the Brain of Cows With Bovine Spongiform Encephalopathy Ascend in Afferent Neurons to the Simian Central Nervous System and Spread to Tonsils and Spleen at a Late Stage of the Incubation Period. J. Infect. Dis. 2015, 212, 1459–1468. [CrossRef]
- 57. Haik, S.; Faucheux, B.A.; Sazdovitch, V.; Privat, N.; Kemeny, J.L.; Perret-Liaudet, A.; Hauw, J.J. The sympathetic nervous system is involved in variant Creutzfeldt-Jakob disease. *Nat. Med.* **2003**, *9*, 1121–1123. [CrossRef]
- 58. Ironside, J.W. Pathology of variant Creutzfeldt-Jakob disease. Arch. Virol. Suppl. 2000, 143–151. [CrossRef]
- 59. Thomzig, A.; Kratzel, C.; Lenz, G.; Kruger, D.; Beekes, M. Widespread PrPSc accumulation in muscles of hamsters orally infected with scrapie. *EMBO Rep.* **2003**, *4*, 530–533. [CrossRef] [PubMed]
- 60. Thomzig, A.; Schulz-Schaeffer, W.; Kratzel, C.; Mai, J.; Beekes, M. Preclinical deposition of pathological prion protein PrPSc in muscles of hamsters orally exposed to scrapie. *J. Clin. Investig.* **2004**, *113*, 1465–1472. [CrossRef]
- 61. Thomzig, A.; Schulz-Schaeffer, W.; Wrede, A.; Wemheuer, W.; Brenig, B.; Kratzel, C.; Lemmer, K.; Beekes, M. Accumulation of pathological prion protein PrPSc in the skin of animals with experimental and natural scrapie. *PLoS Pathog.* **2007**, *3*, e66. [CrossRef]
- Sisó, S.; Jeffrey, M.; González, L. Neuroinvasion in sheep transmissible spongiform encephalopathies: The role of the haematogenous route. *Neuropathol. Appl. Neurobiol.* 2009, 35, 232–246. [CrossRef]
- 63. González, L.; Pitarch, J.L.; Martin, S.; Thurston, L.; Moore, J.; Acín, C.; Jeffrey, M. Identical pathogenesis and neuropathological phenotype of scrapie in valine, arginine, glutamine/valine, arginine, glutamine sheep infected experimentally by the oral and conjunctival routes. *J. Comp. Pathol.* **2014**, *150*, 47–56. [CrossRef]
- 64. Braak, H.; Ghebremedhin, E.; Rüb, U.; Bratzke, H.; Del Tredici, K. Stages in the development of Parkinson's disease-related pathology. *Cell Tissue Res.* 2004, 318, 121–134. [CrossRef]
- 65. Lee, H.J.; Patel, S.; Lee, S.J. Intravesicular localization and exocytosis of alpha-synuclein and its aggregates. *J. Neurosci.* 2005, 25, 6016–6024. [CrossRef] [PubMed]
- 66. Lee, H.J.; Suk, J.E.; Bae, E.J.; Lee, J.H.; Paik, S.R.; Lee, S.J. Assembly-dependent endocytosis and clearance of extracellular alpha-synuclein. *Int. J. Biochem. Cell Biol.* **2008**, *40*, 1835–1849. [CrossRef] [PubMed]

- 67. Luk, K.C.; Song, C.; O'Brien, P.; Stieber, A.; Branch, J.R.; Brunden, K.R.; Trojanowski, J.Q.; Lee, V.M. Exogenous alpha-synuclein fibrils seed the formation of Lewy body-like intracellular inclusions in cultured cells. *Proc. Natl. Acad. Sci. USA* **2009**, *106*, 20051–20056. [CrossRef] [PubMed]
- Volpicelli-Daley, L.A.; Luk, K.C.; Patel, T.P.; Tanik, S.A.; Riddle, D.M.; Stieber, A.; Meaney, D.F.; Trojanowski, J.Q.; Lee, V.M. Exogenous alpha-synuclein fibrils induce Lewy body pathology leading to synaptic dysfunction and neuron death. *Neuron* 2011, 72, 57–71. [CrossRef]
- Phillips, R.J.; Walter, G.C.; Wilder, S.L.; Baronowsky, E.A.; Powley, T.L. Alpha-synuclein-immunopositive myenteric neurons and vagal preganglionic terminals: Autonomic pathway implicated in Parkinson's disease? *Neuroscience* 2008, 153, 733–750. [CrossRef] [PubMed]
- Braak, H.; Sastre, M.; Bohl, J.R.; de Vos, R.A.; Del Tredici, K. Parkinson's disease: Lesions in dorsal horn layer I, involvement of parasympathetic and sympathetic pre- and postganglionic neurons. *Acta Neuropathol.* 2007, 113, 421–429. [CrossRef] [PubMed]
- Del Tredici, K.; Braak, H. Spinal cord lesions in sporadic Parkinson's disease. Acta Neuropathol. 2012, 124, 643–664. [CrossRef] [PubMed]
- 72. Bloch, A.; Probst, A.; Bissig, H.; Adams, H.; Tolnay, M. Alpha-synuclein pathology of the spinal and peripheral autonomic nervous system in neurologically unimpaired elderly subjects. *Neuropathol. Appl. Neurobiol.* **2006**, *32*, 284–295. [CrossRef]
- 73. Braak, H.; Del Tredici, K. Neuropathological Staging of Brain Pathology in Sporadic Parkinson's disease: Separating the Wheat from the Chaff. *J. Parkinsons Dis.* **2017**, *7*, S71–S85. [CrossRef] [PubMed]
- 74. Klingelhoefer, L.; Reichmann, H. Pathogenesis of Parkinson disease–the gut-brain axis and environmental factors. *Nat. Rev. Neurol.* **2015**, *11*, 625–636. [CrossRef] [PubMed]
- 75. Rao, M.; Gershon, M.D. The bowel and beyond: The enteric nervous system in neurological disorders. *Nat. Rev. Gastroenterol. Hepatol.* **2016**, *13*, 517–528. [CrossRef]
- 76. Braak, H.; de Vos, R.A.; Bohl, J.; Del, T.K. Gastric alpha-synuclein immunoreactive inclusions in Meissner's and Auerbach's plexuses in cases staged for Parkinson's disease-related brain pathology. *Neurosci.Lett.* **2006**, *396*, 67–72. [CrossRef] [PubMed]
- 77. Duda, J.E.; Giasson, B.I.; Mabon, M.E.; Lee, V.M.; Trojanowski, J.Q. Novel antibodies to synuclein show abundant striatal pathology in Lewy body diseases. *Ann. Neurol.* **2002**, *52*, 205–210. [CrossRef]
- 78. Duda, J.E.; Giasson, B.I.; Mabon, M.E.; Miller, D.C.; Golbe, L.I.; Lee, V.M.; Trojanowski, J.Q. Concurrence of alpha-synuclein and tau brain pathology in the Contursi kindred. *Acta Neuropathol.* **2002**, *104*, 7–11. [CrossRef]
- 79. Giasson, B.I.; Duda, J.E.; Quinn, S.M.; Zhang, B.; Trojanowski, J.Q.; Lee, V.M. Neuronal alpha-synucleinopathy with severe movement disorder in mice expressing A53T human alpha-synuclein. *Neuron* **2002**, *34*, 521–533. [CrossRef]
- 80. Schulz-Schaeffer, W.J. Is cell death primary or secondary in the pathophysiology of idiopathic Parkinson's disease? *Biomolecules* **2015**, *5*, 1467–1479. [CrossRef]
- 81. Kalaitzakis, M.E.; Graeber, M.B.; Gentleman, S.M.; Pearce, R.K. The dorsal motor nucleus of the vagus is not an obligatory trigger site of Parkinson's disease: A critical analysis of alpha-synuclein staging. *Neuropathol. Appl. Neurobiol.* **2008**, *34*, 284–295. [CrossRef]
- 82. Jellinger, K.A. A critical evaluation of current staging of alpha-synuclein pathology in Lewy body disorders. *Biochim. Biophys. Acta* **2009**, 1792, 730–740. [CrossRef] [PubMed]
- 83. Halliday, G.; McCann, H.; Shepherd, C. Evaluation of the Braak hypothesis: How far can it explain the pathogenesis of Parkinson's disease? *Expert Rev. Neurother.* **2012**, *12*, 673–686. [CrossRef] [PubMed]
- 84. Berg, D.; Postuma, R.B.; Bloem, B.; Chan, P.; Dubois, B.; Gasser, T.; Goetz, C.G.; Halliday, G.M.; Hardy, J.; Lang, A.E.; et al. Time to redefine PD? Introductory statement of the MDS Task Force on the definition of Parkinson's disease. *Mov. Disord.* 2014, 29, 454–462. [CrossRef]
- 85. Attems, J.; Jellinger, K.A. The dorsal motor nucleus of the vagus is not an obligatory trigger site of Parkinson's disease. *Neuropathol. Appl. Neurobiol.* **2008**, *34*, 466–467. [CrossRef]
- 86. Jellinger, K.A. Is Braak staging valid for all types of Parkinson's disease? J. Neural Transm. 2019, 126, 423–431. [CrossRef]
- 87. Adler, C.H.; Beach, T.G. Neuropathological basis of nonmotor manifestations of Parkinson's disease. *Mov. Disord.* 2016, 31, 1114–1119. [CrossRef]
- 88. Borghammer, P.; Van Den Berge, N. Brain-First versus Gut-First Parkinson's Disease: A Hypothesis. J. Parkinsons Dis. 2019, 9, S281–S295. [CrossRef]
- 89. Beach, T.G.; Adler, C.H.; Sue, L.I.; Vedders, L.; Lue, L.; White Iii, C.L.; Akiyama, H.; Caviness, J.N.; Shill, H.A.; Sabbagh, M.N.; et al. Multi-organ distribution of phosphorylated alpha-synuclein histopathology in subjects with Lewy body disorders. *Acta Neuropathol.* **2010**, *119*, 689–702. [CrossRef] [PubMed]
- 90. Svensson, E.; Horváth-Puhó, E.; Thomsen, R.W.; Djurhuus, J.C.; Pedersen, L.; Borghammer, P.; Sørensen, H.T. Vagotomy and subsequent risk of Parkinson's disease. *Ann. Neurol.* **2015**, *78*, 522–529. [CrossRef]
- Liu, B.; Fang, F.; Pedersen, N.L.; Tillander, A.; Ludvigsson, J.F.; Ekbom, A.; Svenningsson, P.; Chen, H.; Wirdefeldt, K. Vagotomy and Parkinson disease: A Swedish register-based matched-cohort study. *Neurology* 2017, *88*, 1996–2002. [CrossRef]
- 92. Tysnes, O.B.; Kenborg, L.; Herlofson, K.; Steding-Jessen, M.; Horn, A.; Olsen, J.H.; Reichmann, H. Does vagotomy reduce the risk of Parkinson's disease? *Ann. Neurol.* 2015, *78*, 1011–1012. [CrossRef] [PubMed]
- 93. Szereda-Przestaszewska, M. Retrograde degeneration within the dorsal motor vagal nucleus following bilateral vagotomy in rabbits. *Acta Anat.* **1985**, *121*, 133–139. [CrossRef] [PubMed]

- 94. Ling, E.A.; Shieh, J.Y.; Wen, C.Y.; Yick, T.Y.; Wong, W.C. The dorsal motor nucleus of the vagus nerve of the hamster: Ultrastructure of vagal neurons and their responses to vagotomy. J. Anat. 1987, 152, 161–172.
- 95. Ling, E.A.; Wong, W.C.; Yick, T.Y.; Leong, S.K. Ultrastructural changes in the dorsal motor nucleus of monkey following bilateral cervical vagotomy. *J. Neurocytol.* **1986**, *15*, 1–15. [CrossRef] [PubMed]
- Leclair-Visonneau, L.; Neunlist, M.; Derkinderen, P.; Lebouvier, T. The gut in Parkinson's disease: Bottom-up, top-down, or neither? *Neurogastroenterol. Motil.* 2020, 32, e13777. [CrossRef] [PubMed]
- 97. Holmqvist, S.; Chutna, O.; Bousset, L.; Aldrin-Kirk, P.; Li, W.; Björklund, T.; Wang, Z.Y.; Roybon, L.; Melki, R.; Li, J.Y. Direct evidence of Parkinson pathology spread from the gastrointestinal tract to the brain in rats. *Acta Neuropathol.* **2014**, *128*, 805–820. [CrossRef]
- Arotcarena, M.L.; Dovero, S.; Prigent, A.; Bourdenx, M.; Camus, S.; Porras, G.; Thiolat, M.L.; Tasselli, M.; Aubert, P.; Kruse, N.; et al. Bidirectional gut-to-brain and brain-to-gut propagation of synucleinopathy in non-human primates. *Brain* 2020, 143, 1462–1475. [CrossRef]
- 99. Thomzig, A.; Wagenführ, K.; Pinder, P.; Joncic, M.; Schulz-Schaeffer, W.J.; Beekes, M. Transmissible α-synuclein seeding activity in brain and stomach of patients with Parkinson's disease. *Acta Neuropathol.* **2021**, *141*, 861–879. [CrossRef]
- Recasens, A.; Dehay, B.; Bove, J.; Carballo-Carbajal, I.; Dovero, S.; Perez-Villalba, A.; Fernagut, P.O.; Blesa, J.; Parent, A.; Perier, C.; et al. Lewy body extracts from Parkinson disease brains trigger alpha-synuclein pathology and neurodegeneration in mice and monkeys. *Ann. Neurol.* 2014, 75, 351–362. [CrossRef]
- 101. Prusiner, S.B.; Woerman, A.L.; Mordes, D.A.; Watts, J.C.; Rampersaud, R.; Berry, D.B.; Patel, S.; Oehler, A.; Lowe, J.K.; Kravitz, S.N.; et al. Evidence for alpha-synuclein prions causing multiple system atrophy in humans with parkinsonism. *Proc. Natl. Acad. Sci. USA* 2015, *112*, E5308–E5317. [CrossRef] [PubMed]
- 102. Recasens, A.; Carballo-Carbajal, I.; Parent, A.; Bové, J.; Gelpi, E.; Tolosa, E.; Vila, M. Lack of pathogenic potential of peripheral α-synuclein aggregates from Parkinson's disease patients. *Acta Neuropathol. Commun.* **2018**, *6*, 8. [CrossRef]
- Brundin, P.; Melki, R. Prying into the Prion Hypothesis for Parkinson's Disease. J. Neurosci. 2017, 37, 9808–9818. [CrossRef]
  [PubMed]
- 104. Kujawska, M.; Jodynis-Liebert, J. What is the evidence that Parkinson's disease is a prion disorder, which originates in the gut? *Int. J. Mol. Sci.* 2018, 19, 3573. [CrossRef] [PubMed]
- 105. Breen, D.P.; Halliday, G.M.; Lang, A.E. Gut-brain axis and the spread of α-synuclein pathology: Vagal highway or dead end? *Mov. Disord.* 2019, 34, 307–316. [CrossRef] [PubMed]
- 106. Engelender, S.; Isacson, O. The threshold theory for Parkinson's disease. Trends Neurosci. 2017, 40, 4–14. [CrossRef] [PubMed]
- 107. Groveman, B.R.; Foliaki, S.T.; Orru, C.D.; Zanusso, G.; Carroll, J.A.; Race, B.; Haigh, C.L. Sporadic Creutzfeldt-Jakob disease prion infection of human cerebral organoids. *Acta Neuropathol. Commun.* **2019**, *7*, 90. [CrossRef] [PubMed]
- 108. Groveman, B.R.; Walters, R.; Haigh, C.L. Using our mini-brains: Cerebral organoids as an improved cellular model for human prion disease. *Neural Regen. Res.* 2020, *15*, 1019–1020. [CrossRef]
- 109. Faustino Martins, J.M.; Fischer, C.; Urzi, A.; Vidal, R.; Kunz, S.; Ruffault, P.L.; Kabuss, L.; Hube, I.; Gazzerro, E.; Birchmeier, C.; et al. Self-organizing 3D human trunk neuromuscular organoids. *Cell Stem Cell* **2020**, *26*, 172–186. [CrossRef]
- 110. Davis, S.M. Parkinson's Disease, Smoking, and Lower Endoscopy. *medRxiv* 2020. [CrossRef]
- 111. Borghammer, P.; Knudsen, K.; Fedorova, T.D.; Brooks, D.J. Imaging Parkinson's disease below the neck. *NPJ Parkinsons Dis.* **2017**, 3, 15. [CrossRef]
- 112. Pinder, P.; Thomzig, A.; Schulz-Schaeffer, W.J.; Beekes, M. Alpha-synuclein seeds of Parkinson's disease show high prionexceeding resistance to steam sterilization. *J. Hosp. Infect.* **2021**, *108*, 25–32. [CrossRef]
- 113. Groveman, B.R.; Orrù, C.D.; Hughson, A.G.; Raymond, L.D.; Zanusso, G.; Ghetti, B.; Campbell, K.J.; Safar, J.; Galasko, D.; Caughey, B. Rapid and ultra-sensitive quantitation of disease-associated α-synuclein seeds in brain and cerebrospinal fluid by αSyn RT-QuIC. *Acta Neuropathol. Commun.* 2018, *6*, 7. [CrossRef]
- 114. Wang, Z.; Becker, K.; Donadio, V.; Siedlak, S.; Yuan, J.; Rezaee, M.; Incensi, A.; Kuzkina, A.; Orrú, C.D.; Tatsuoka, C.; et al. Skin α-Synuclein Aggregation Seeding Activity as a Novel Biomarker for Parkinson Disease. *JAMA Neurol.* 2020, 78, 30–40. [CrossRef] [PubMed]
- 115. Bargar, C.; Wang, W.; Gunzler, S.A.; LeFevre, A.; Wang, Z.; Lerner, A.J.; Singh, N.; Tatsuoka, C.; Appleby, B.; Zhu, X.; et al. Streamlined alpha-synuclein RT-QuIC assay for various biospecimens in Parkinson's disease and dementia with Lewy bodies. *Acta Neuropathol. Commun.* 2021, 9, 62. [CrossRef] [PubMed]
- 116. Shahnawaz, M.; Mukherjee, A.; Pritzkow, S.; Mendez, N.; Rabadia, P.; Liu, X.; Hu, B.; Schmeichel, A.; Singer, W.; Wu, G.; et al. Discriminating α-synuclein strains in Parkinson's disease and multiple system atrophy. *Nature* 2020, 578, 273–277. [CrossRef] [PubMed]
- 117. Manne, S.; Kondru, N.; Jin, H.; Serrano, G.E.; Anantharam, V.; Kanthasamy, A.; Adler, C.H.; Beach, T.G.; Kanthasamy, A.G. Blinded RT-QuIC Analysis of α-Synuclein Biomarker in Skin Tissue From Parkinson's Disease Patients. *Mov. Disord.* 2020, 35, 2230–2239. [CrossRef]